

Lipschütz ulcer is a challenge in clinical practice, it is usually under-diagnosed or misdiagnosed. Furthermore, there is high anxiety and confusion for patients and their families as the diagnosis of the herpes simplex virus is often presumptively made. Therefore, the authors highlight to keep in mind this unusual diagnosis especially in a young girl or adolescent with acute genital ulcers.

Financial support

This article was funded by the Universidad de La Frontera [DI13-0051].

Authors' contributions

Fabiola Schafer: Approval of the final version of the manuscript.; drafting and editing of the manuscript; collection, analysis, and interpretation of data; participation in study design; critical review of the literature; critical review of the manuscript.

Rodrigo Miranda: Approval of the final version of the manuscript; drafting and editing of the manuscript; collection, analysis, and interpretation of data; participation in study design; critical review of the literature; critical review of the manuscript.

Conflicts of interest

None declared.

References

- Moise A, Nervo P, Doyen J, Kridelka F, Maquet J, Vandenbosche G. Ulcer of Lipschutz, a rare and unknown cause of genital ulceration. *Facts Views Vis Obgyn*. 2018;10:55–7.
- Visentin D, Driul L, Buligan C, Angarkhayeva A, Pinzani C, Martina MD, et al. Ulcus vulvae acutum – A case of genital ulcers in adolescent girl. *Case Rep Womens Health*. 2016;9:4–6.
- Limperg T, Bledsoe M, Strickland J, Jackson MA. Respiratory Pathogen Evaluation for Lipschütz Ulcer. *J Pediatr Adolesc Gynecol*. 2018;31:212.
- Koliou M, Kakourou T, Richter J, Christodoulou C, Soteriades E. *Mycoplasma pneumoniae* as a cause of vulvar ulcers in a non-sexually active girl: a case report. *Journal of Medical Case Reports*. 2017;11:187.
- Schindler A, Azevedo C, Avritscher A, Tamura M, Podgaec S. Acute genital ulcers: keep Lipschütz ulcer in mind. *Arch Gynecol Obstet*. 2018;298:927–31.

Fabiola Schafer  ^{a,*}, Rodrigo Miranda  ^b

^a *Department of Medical Specialties, School of Medicine, Universidad de La Frontera, Temuco, Chile*

^b *Department of Internal Medicine, School of Medicine, Universidad de La Frontera, Temuco, Chile*

* Corresponding author.

E-mail: fdschafe@gmail.com (F. Schafer).

Received 19 October 2020; accepted 3 December 2020

Available online 13 July 2022

<https://doi.org/10.1016/j.abd.2020.12.018>

0365-0596/ © 2022 Sociedade Brasileira de Dermatologia.

Published by Elsevier España, S.L.U. This is an open access article under the CC BY license (<http://creativecommons.org/licenses/by/4.0/>).

An unusual presentation of cutaneous pseudolymphoma[☆]



Dear Editor,

Cutaneous Pseudolymphoma (CPL) refers to reactive lymphoid proliferation simulating cutaneous lymphomas. CPL may occur in response to many kinds of foreign antigens or factors, such as injected substances, tattoos, arthropod bites, and so on.¹ However, in many cases, the reasons cannot be identified, hence the term idiopathic CPL. CPL has various clinical presentations, usually including red plaques, papules, and nodules. Herein, we report a case of idiopathic CPL with subcutaneous nodules on the back.

A 31-year-old man presented with a 3-month history of two asymptomatic subcutaneous nodules on his back. He was otherwise healthy and there was no history of preceding illness, injected substances, vaccination, or insect bite. Physical examination revealed two coin-sized subcutaneous nodules palpable on his back (Fig. 1). The skin overlying

the nodules was normal. There was no lymphadenopathy or hepatosplenomegaly. The supposed clinical diagnosis of the



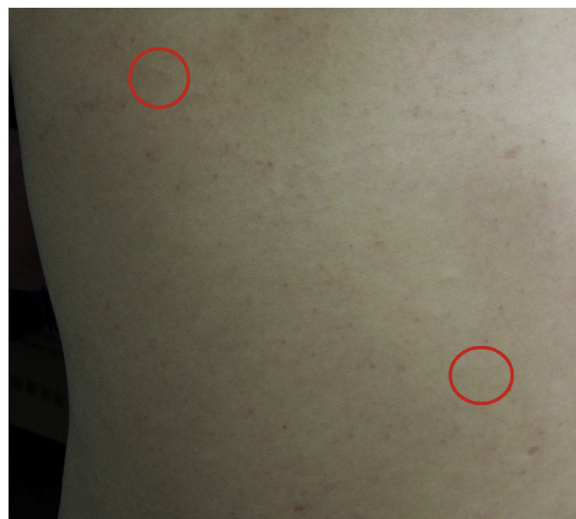

Figure 1 Clinical features at presentation. Two coin-sized subcutaneous nodules on the back (red circle), and the skin overlying the nodules was normal.

[☆] Study conducted at the Department of Dermatology, China-Japan Friendship Hospital, Beijing, China.

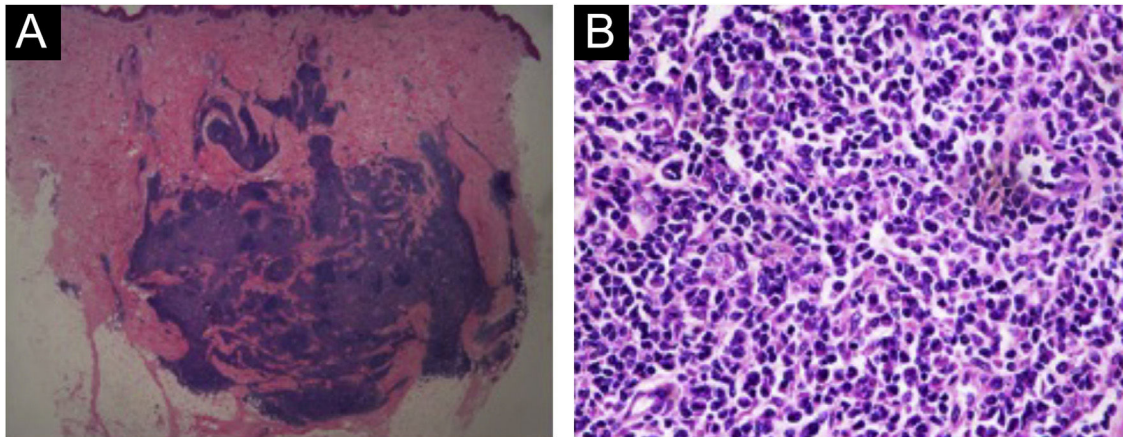

Figure 2 (A), lymphocytic nodular infiltrate with several reactive germinal centers extending into subcutaneous fat (Hematoxylin & eosin, $\times 10$). (B), Some large, mildly irregular nucleus between the follicles (Hematoxylin & eosin, $\times 400$).

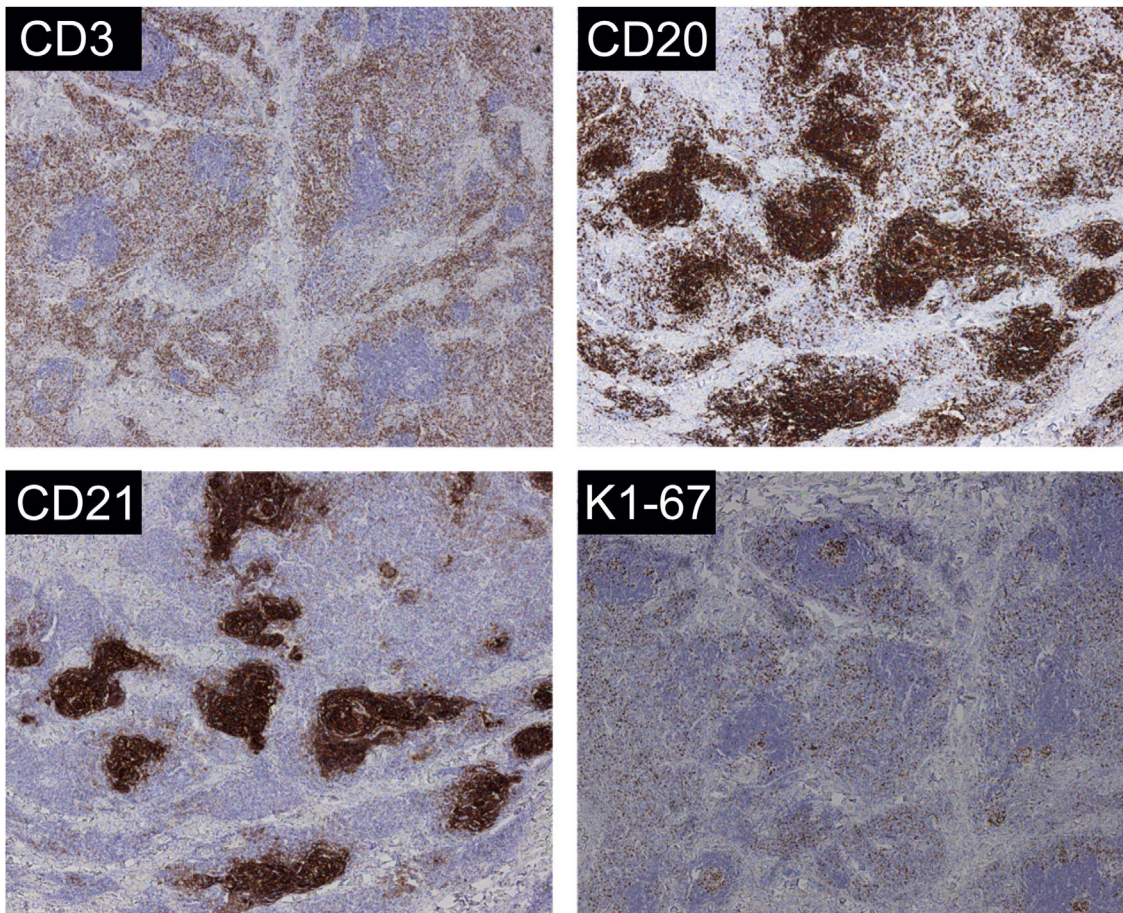

Figure 3 Immunohistochemistry of CD3, CD20, CD21, Ki67 (about 15%) were positive (original magnification $\times 40$).

nodules was lipoma before the biopsy. Tests for HBsAg, anti-HCV antibody, anti-HIV antibody, and syphilis antibody were negative. Chest, abdominal and pelvic CT did not reveal any abnormality. The biopsy specimen taken from a subcutaneous nodule showed lymphocytic nodular infiltrate with several reactive germinal centers, extending into subcutaneous fat (Fig. 2a). Some nuclei between the follicles

were large and mildly irregular (Fig. 2b). Immunohistochemistry demonstrated positive for CD3, CD4, CD8, CD20, CD138, KAPPA (few and scattered), LAMBDA (few and scattered), Ki67 (presented a level proliferation index of about 15%), and negative for CD30. CD21 expression exhibited atrophic follicular dendritic cell network (Fig. 3). Polymerase chain reaction amplification showed polyclonality

for immunoglobulin heavy chain and T-cell gamma chain gene rearrangements. Based on the above findings, a diagnosis of idiopathic CPL was rendered. The patient received surgical therapy. In the following-up seven years, the lesions did not reappear, and the patient was healthy.

Cutaneous Pseudolymphoma (CPL) is not an uncommon condition, which considers a group of benign cutaneous lymphoproliferative disorders and very rarely progresses to lymphoma. The clinical presentation of CPL has a wide spectrum. The most common clinical manifestations are red to violaceous nodules, papules, or plaques on the exposed areas, especially on the face and neck. Subcutaneous nodules, as in our case, are the uncommon presentation of CPL, which have been described in several cases occurring secondary to feline scratches or injection of vaccines.^{2–4} In addition, the lesions in previous cases are all on extremities, especially upper arms. However, an etiology cannot be identified in our case, and the subcutaneous nodules are on the back. To our knowledge, this is the first report of idiopathic CPL with subcutaneous nodules on the back. CPL may resolve spontaneously or persist indefinitely. There are no specific treatments for CPL. Present therapeutic approaches include surgical excision, photodynamic therapy, interferon, radiotherapy, topical corticosteroids, and so on. Despite a relatively good prognosis, a few CPL can progress to lymphoma,⁵ so a long-term follow-up is indispensable.

Financial support

None declared.

Authors' contributions

Ying Wang: Approval of final version of the manuscript; conception and planning of the study; drafting and editing of the manuscript.

Sitong Li: Approval of final version of the manuscript; participation in the design of the study.

Yanping Bai: Approval of final version of the manuscript; conception and planning of the study.

Zhancai Zheng: Approval of final version of the manuscript; conception and planning of the study; drafting and editing of the manuscript; critical review of the literature; critical review of the manuscript.

Conflicts of interest

None declared.

References

- Mitteldorf C, Kempf W. Cutaneous pseudolymphoma — a review on the spectrum and a proposal for a new classification. *J Cutan Pathol.* 2020;47:76–97.
- Madhogaria S, Carr RA, Gach JE. Childhood cutaneous lymphoid hyperplasia following feline scratches. *Pediatr Dermatol.* 2010;27:294–7.
- Cerroni L, Borroni RG, Massone C, Chott A, Kerl H. Cutaneous B-cell pseudolymphoma at the site of vaccination. *Am J Dermatopathol.* 2007;29:538–42.
- Chong H, Brady K, Metz D, Calonje E. Persistent nodules at injection sites (aluminium granuloma) — clinicopathological study of 14 cases with a diverse range of histological reaction patterns. *Histopathology.* 2006;48:182–8.
- Kulow BF, Cuauling H, Steele P, VanHorn J, Breneman JC, Mutasim DF, et al. Progression of cutaneous B-cell pseudolymphoma to cutaneous B-cell lymphoma. *J Cutan Med Surg.* 2002;6:519–28.

Ying Wang , Sitong Li , Yanping Bai ,
Zhancai Zheng *

Department of Dermatology, China-Japan Friendship Hospital, Beijing, China

* Corresponding author.

E-mail: drzhengzhancai@163.com (Z. Zheng).

Received 18 October 2020; accepted 17 November 2020

Available online 16 July 2022

<https://doi.org/10.1016/j.abd.2020.11.019>

0365-0596/ © 2022 Published by Elsevier España, S.L.U. on behalf of Sociedade Brasileira de Dermatologia. This is an open access article under the CC BY license (<http://creativecommons.org/licenses/by/4.0/>).

Cutaneous tuberculosis chancre: case description in a child[☆]



Dear Editor,

Cutaneous tuberculosis (CTB) is an infection caused by *Mycobacterium tuberculosis*, *M. bovis* or Bacillus Calmette-Guérin (BCG), used in immunizations. Clinical

manifestations are variable and depend on several factors, such as the host's immune status.^{1,2}

The extrapulmonary forms of tuberculosis account for approximately 10% of cases, with 1% to 2% occurring on the skin.^{3,4} Children have this form of disease more frequently, possibly due to the immaturity of their immune system.

An eight-year-old male patient presented with an erythematous papule on the medial aspect of the right thigh, which developed into an ulcerated nodule followed by the appearance of another ulcerated nodule nearby after a few days (Fig. 1). He denied local trauma or systemic symptoms. On dermatological examination, there was an indurated plaque with 2 well-defined lesions (measuring 3 × 2 cm and

[☆] Study conducted at the Department of Infectology, Dermatology, Diagnostic Imaging and Radiotherapy, Faculdade de Medicina, Universidade Estadual Paulista, Botucatu, SP, Brazil.