



TROPICAL/INFECTOPARASITARY DERMATOLOGY

Successful treatment of diffuse cutaneous leishmaniasis caused by *Leishmania amazonensis*☆☆☆



Raimunda Nonata Ribeiro Sampaio ^{*}, Marina Freitas Ferreira , Sofia Sales Martins ,
Jorgeth de Oliveira Carneiro da Motta 

Hospital Universitário de Brasília, Universidade de Brasília, Brasília, DF, Brazil

Received 15 September 2020; accepted 21 March 2021

Available online 15 July 2021

KEYWORDS

Allopurinol;
Antimony;
Recurrence;
Therapy;
Diffuse cutaneous
leishmaniasis

Abstract Diffuse cutaneous leishmaniasis is a rare universal disease associated with an inadequate host cell immune response, caused by different species: *infantum*, *aethiopica*, *major*, *mexicana*, and others, which presents the challenge of a poor therapeutic response. In Brazil, it is caused by *L. amazonensis*. A case confirmed by histopathology with an abundance of vacuolated macrophages full of amastigotes and lymphocyte scarcity, identified by RFLP-ITS1PCR and *in vitro* decrease and exhaustion of the host cell immune response to *L. amazonensis* antigen, was treated early (3 months after the onset) with Glucantime (2 months) and allopurinol (29 months) with clinical cure, after a follow-up for 30 months after treatment.

© 2021 Sociedade Brasileira de Dermatologia. Published by Elsevier España, S.L.U. This is an open access article under the CC BY license (<https://creativecommons.org/licenses/by/4.0/>).

Diffuse cutaneous leishmaniasis (DCL) is a rare universal disease associated with an inadequate host cell immune response, caused by different species: *infantum*, *aethiopica*, *major*, *mexicana* and others. In Brazil, it is caused by *L. amazonensis*, perhaps a subspecies that, upon

failure of the host's cell response, replicates uncontrollably, resulting in disease severity and chronicity.

In its initial form, it usually presents as a slow-growing erythematous macula or plaque, simulating diseases such as lupus vulgaris, sarcoidosis and others. Subsequently, after an average of 3 years, it spreads with the formation of plaques, usually non-ulcerated nodules and not affecting the mucosa, characterizing the best-known picture of diffuse cutaneous leishmaniasis by *Leishmania (L) amazonensis*.

Its treatment represents a challenge due to constant recurrences, but the knowledge related to its treatment is limited to clinical cases. Initially, it was performed with conventional monotherapy.^{1,2} More recently, the time of treatment with monotherapy has been prolonged and a combination of drugs has also been used, both with failure

* How to cite this article: Sampaio RNR, Ferreira MF, Martins SS, Motta JOC. Successful treatment of diffuse cutaneous leishmaniasis caused by *Leishmania amazonensis*. An Bras Dermatol. 2021;96:602–4.

☆☆ Study conducted at the Hospital Universitário de Brasília and Dermatocology Laboratory, Faculty of Medicine, Universidade de Brasília, DF, Brazil.

* Corresponding author.

E-mail: rnrsampai@hotmail.com (R.N. Sampaio).



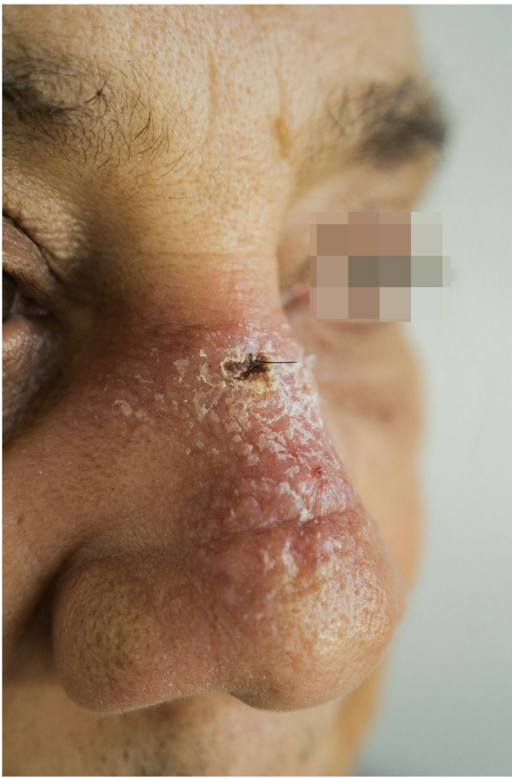

Figure 1 Erythematous, scaling plaque on the nose.

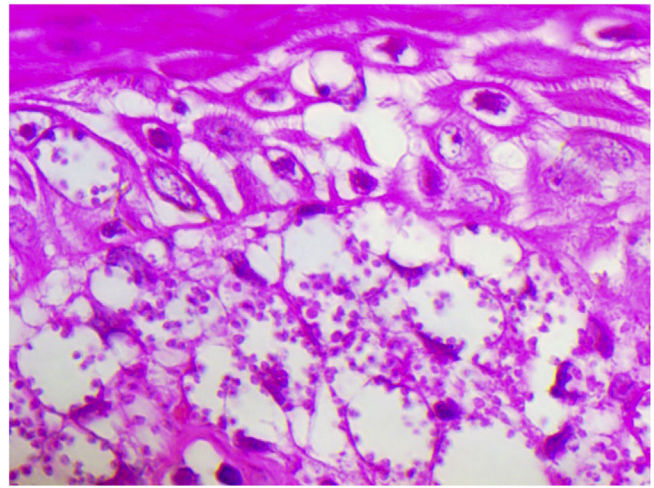

Figure 2 Vacuolated macrophages containing abundant amastigotes (Hematoxylin & eosin, $\times 400$).



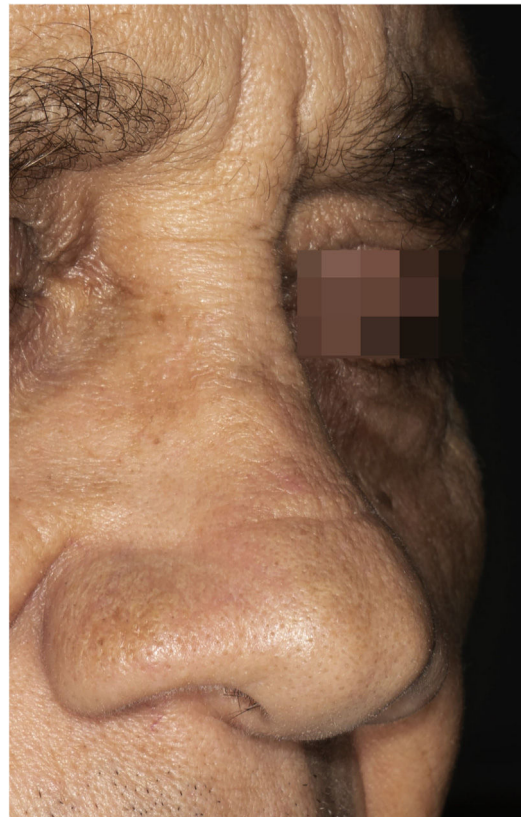

Figure 3 Atrophic and dyschromic scar on the dorsum of the nose.

reports.^{3,4} This is the report of a case of DCL diagnosed early and successfully treated with N-methyl glucamine antimonyate (NMG) associated with allopurinol.

A 65-year-old male patient, born in the state of Minas Gerais, had an erythematous plaque measuring 4×2 cm on the dorsum of the nose (Fig. 1), which had appeared 2 months after going fishing in the state of Amazonas. The smear showed abundant parasites, fast-growing culture, and the identification of *L. amazonensis* (RFLP-ITS1PCR). Montenegro's intradermoreaction and indirect immunofluorescence were negative. Histopathological analysis showed an abundance of vacuolated macrophages full of leishmania and lymphocyte scarcity (Fig. 2). The *in vitro* assay of the patient's peripheral blood showed decrease and exhaustion of the host's cell immune response to the *L. amazonensis* antigen, detected by flow cytometry. After 3 months of evolution, the patient was initially treated with NMG 20 mgSbV/kg/day for 20 days without improvement. Soon, the antimony was reintroduced associated with 1,200 mg of allopurinol/day for 2 months (cumulative dose of 44,625 mgSbV) and the lesion regressed to mild infiltration at the time when the antimony was suspended while allopurinol was maintained for 29 months with gradual dose reductions. Thirty months after the end of the treatment, the patient had only a dyschromic atrophic scar (Fig. 3).

Both the diagnosis and treatment were early. The time-to-cure ratio in American tegumentary leishmaniasis (ATL) is believed to be inversely proportional.⁵ In DCL cases, there seems to be a PD-L1-mediated T lymphocyte depletion leading to low cytotoxicity and low IFN γ production in response to the leishmania antigen *in vitro*.^{6,7} On the other hand, the antimony destroys the parasites through direct action and

indirectly increases the phagocytosis of monocytes and neutrophils and the superoxide anion. Allopurinol, in turn, is a leishmanicidal and immunomodulator.⁸

The strategy to improve the effectiveness of antimony using an immunomodulator is promising, according to some researchers.⁹ Also, targeted therapy involving the PD-1/PDL-1 pathway was effective in reducing the parasite load in a murine model and constitutes a hopeful strategy after the failure of traditional drugs.¹⁰ Finally, it is worth asking to what extent, the early and prolonged treatment may

have influenced the therapeutic outcome of this case of DCL and whether they may indicate perspectives for a successful future treatment.

Financial support

FUNADERM (Notice 2016); Fundação de Apoio à Pesquisa – Distrito Federal – FAP-DF(Project N. 0193.001447/2016).

Authors' contributions

Raimunda Nonata Ribeiro Sampaio: Conception and design; analysis and interpretation of the data; writing; critical review and final review.

Marina Freitas Ferreira: Collection of clinical data from the medical records; literature review; interpretation; first draft.

Sofia Sales Martins: Laboratory data collection; data interpretation and review.

Jorgeth de Oliveira Carneiro da Motta: Data collection and clinical follow-up; analysis; interpretation and review of data.

Conflicts of interest

None declared.

Acknowledgments

To Dr. Daniel Holanda Barroso and Professor Gustavo Henrique Soares Takano.

References

1. Coelho AC, Trinconi CT, Costa CH, Uliana SR. In vitro and in vivo miltefosine susceptibility of a *Leishmania amazonensis* isolate from a patient with diffuse cutaneous leishmaniasis. *PLoS Negl Trop Dis*. 2014;8(7):e2999.
2. Zerpa O, Ulrich M, Blanco B, Polegre M, Avila A, Matos N, et al. Diffuse cutaneous leishmaniasis responds to miltefosine but then relapses. *Br J Dermatol*. 2007;156:1328–35.
3. Ordaz-Farias A, Munoz-Garza FZ, Sevilla-Gonzalez FK, Arana-Guajardo A, Ocampo-Candini J, Treviño-Garza N, et al. Case report: Transient success using prolonged treatment with miltefosine for a patient with diffuse cutaneous leishmaniasis infected with *Leishmania mexicana mexicana*. *Am J Trop Med Hyg*. 2013;88:153–6.
4. Becker I, Volkow P, Velasco-Castrejon O, Salaiza-Suazo N, Berzunza-Cruz M, Dominguez JS, et al. The efficacy of pentamidine combined with allopurinol and immunotherapy for the treatment of patients with diffuse cutaneous leishmaniasis. *Parasitol Res*. 1999;85:165–70.
5. Borges KT, Nogueira LSC, Sampaio JHD, Tauil PL, Sampaio RNR. Clinical, epidemiological and therapeutic study of 402 patients with american cutaneous leishmaniasis attended at University Hospital of Brasilia, DF, Brazil. *An Bras Dermatol*. 2005;80:249–54.
6. Hernández-Ruiz J, Salaiza-Suazo N, Carrada G, Escoto S, Ruiz-Remigio A, Rosensteins Y, et al. CD8 cells of patients with diffuse cutaneous leishmaniasis display functional exhaustion: the latter is reversed, in vitro, by TLR2 agonists. *PLoS Negl Trop Dis*. 2010;4:e871.
7. Barroso DH, Falcao SAC, da Motta JOC, dos Santos LS, Takano GHS, Gomes CM, et al. PD-L1 May Mediate T-Cell Exhaustion in a Case of Early Diffuse Leishmaniasis Caused by *Leishmania (L.) amazonensis*. *Front Immunol*. 2018;9:1021.
8. Grus F, Augustin A, Loeffler K, Lutz J, Pfeiffer N. Immunological effects of allopurinol in the treatment of experimental autoimmune uveitis (EAU) after onset of the disease. *Eur J Ophthalmol*. 2003;13:185–91.
9. Freézard F, Demicheli C, Ribeiro RR. Pentavalent antimonials: new perspectives for old drugs. *Molecules*. 2009;14:2317–36.
10. da Fonseca-Martins AM, Ramos TD, Pratti JE, Firmino-Cruz L, Gomes DCO, Soong L, et al. Protection induced by anti-PD-1 and anti-PD-L1 treatment in *Leishmania amazonensis*-infected BALB/c mice. *bioRxiv*. 2019:721894.