

Paraneoplastic Sweet's syndrome*

Daniela Gomes Cunha¹, Gabriella Campos-do-Carmo¹, Julia Macchione Marujo¹,
Gustavo Costa Verardino²

DOI: <http://dx.doi.org/10.1590/abd1806-4841.20187353>

Abstract: Sweet's syndrome is a rare dermatosis with little-known pathogenesis, associated with some clinical conditions such as infections, autoimmune diseases, inflammatory bowel diseases, vaccination, medications and neoplasms. Hematologic malignancies are the diseases most related to paraneoplastic Sweet's syndrome, but this clinical entity can also be found occasionally in some solid tumors, including genitourinary tract tumors. We report a rare case of paraneoplastic Sweet's syndrome associated with the diagnosis of cervical cancer.

Keywords: Sweet syndrome; Paraneoplastic syndromes; Uterine cervical neoplasms

INTRODUCTION

Paraneoplastic syndromes are clinical conditions that are related to primary or metastatic tumors but are not directly attributed to the physical effects of these neoplasias. They can occur concomitantly or precede the oncological condition, and the treatment of the neoplasia generally leads to their resolution.

Sweet's syndrome was first described by Robert Douglas Sweet in 1964. It is a rare, etiologically unknown dermatosis that can be idiopathic or associated with certain clinical conditions.¹ Among these conditions are infections, autoimmune diseases, inflammatory bowel diseases, vaccinations, the use of medications, and neoplasias. Hematological neoplasias, particularly acute myeloid leukemia, are the most commonly described, but the condition may also be related to solid tumors, being those of the genitourinary tract the most associated with the syndrome.

CASE REPORT

A 58-year-old female patient, with recent diagnosis and treatment of cervical cancer, was taken to the oncological dermatology clinic of the hospital due to the sudden appearance, five days

earlier, of painful, macular, erythematoviolaceous lesions on the palms, with subsequent emergence of nodular lesions and plaques on the upper and lower limbs. The patient stated that, concomitant to the cutaneous presentation, there was fever (not measured), indisposition and general malaise. She had been treated with three cycles of chemotherapy three months before, the first two with cisplatin combined with radiotherapy, and the last with paclitaxel and carboplatin.

A physical examination found nodular and erythematous lesions, some with a target-like aspect, on the arms and legs; erythematous pseudo-vesicular plaques on the forearms, and painful erythematoviolaceous macules on the palms (Figures 1-3).

Given the clinical findings, Sweet's syndrome was suspected. A hemogram was ordered and a pseudo-vesicular plaque on the left forearm was biopsied. The patient returned with the hemogram results, which showed anemia, discrete leukocytosis, unchanged neutrophils, and thrombocytosis. The results of the histopathological examination were compatible with Sweet's syndrome: hyperkeratosis, foci of parakeratosis, intracorneal neutrophilic mi-

Received 12 August 2017.

Accepted 05 November 2017.

* Work conducted at the Oncological Dermatology Service, Instituto Nacional do Câncer, Rio de Janeiro (RJ), Brazil.

Financial support: None.

Conflict of interests: None.

¹ Oncological Dermatology Service, Instituto Nacional do Câncer, Rio de Janeiro (RJ), Brazil.

² Division of Pathology, Instituto Nacional do Câncer, Rio de Janeiro (RJ), Brazil.

MAILING ADDRESS:

Daniela Gomes Cunha D'Assumpção

E-mail: danielagcunha@gmail.com

©2018 by Anais Brasileiros de Dermatologia





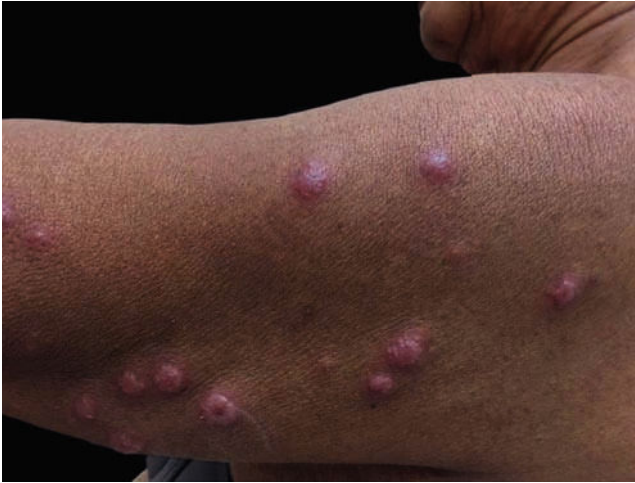

FIGURE 1: Erythematous papules and nodules, some with a target-like aspect, on the left arm



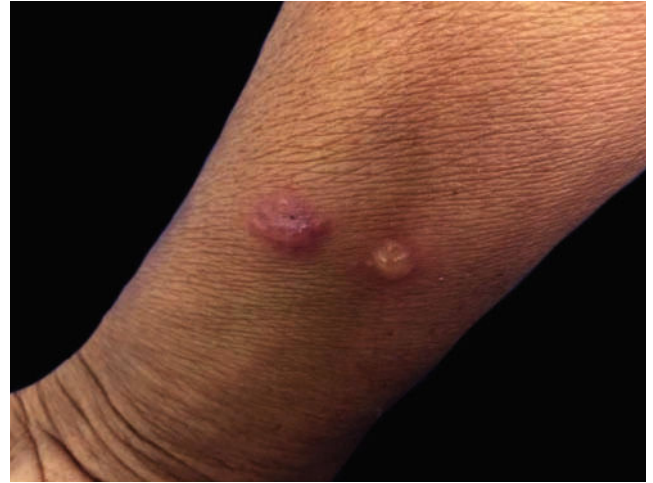

FIGURE 3: Erythematous plaque and nodule with pseudo-vesicular aspect on the right forearm



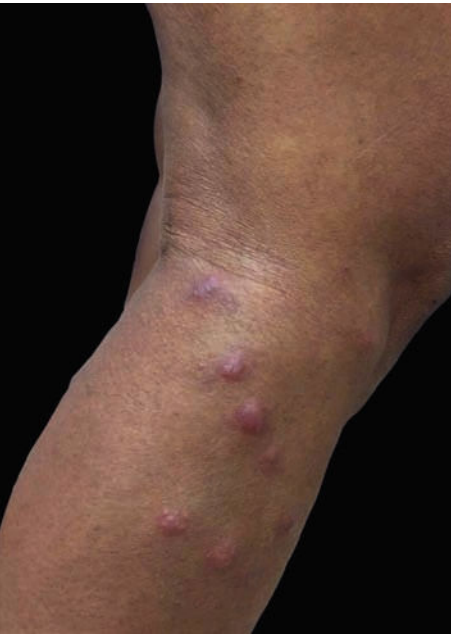

FIGURE 2: Erythematous papules and nodules on the right leg

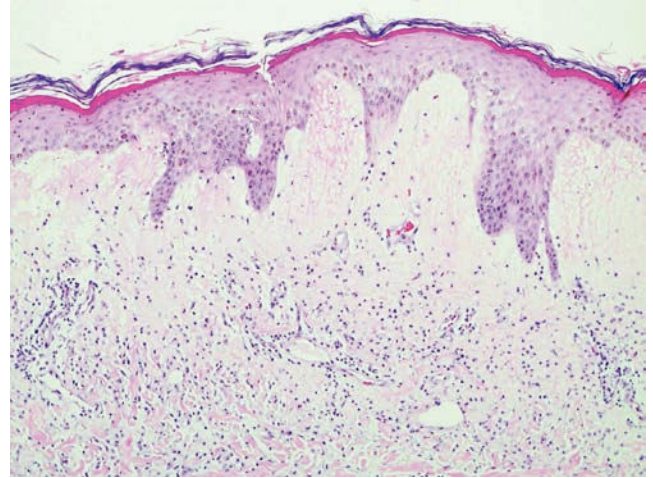

FIGURE 4: Epidermis with mild orthokeratosis and acanthosis, and papillary dermis with abundant edema (pseudo-vesiculation) as well as perivascular and interstitial inflammatory infiltrate, predominantly polymorphonuclear (Hematoxylin & eosin, x100)

croabscesses, subcorneal and papillary dermal edema, and mixed inflammatory infiltrate with leukocytoclasia in the upper dermis (Figures 4 and 5).

Treatment began with prednisone at a dose of 0.5mg/kg/day, with significant improvement of the lesions. The condition recurred with a reduction in the prednisone dosage. The typical presentation of Sweet's syndrome indicated the relapse of the tumor, and the patient was subsequently taken for new treatment. After the reintroduction of chemotherapy and radiotherapy, the patient presented total resolution of the condition without the use of prednisone.

DISCUSSION

Sweet's syndrome is a rare dermatosis characterized by cutaneous lesions, fever, neutrophilia, and dense dermal infiltrate of neutrophils. Clinically, the lesions present as papules, nodules, and taut, painful, erythematous plaques distributed asymmetrically, mainly on the face, neck and upper limbs. Since its first report, this syndrome has been associated with infections, malignant diseases, drugs, autoimmune diseases, and vaccines.¹

Although the pathogenesis is not well known, approximately 21% of the patients that present Sweet's syndrome have some associated malignant disease. Of these, 85% have hematological neoplasias, and 15% have solid tumors, most commonly of the genitourinary tract.² The presence of anemia and of abnormal platelet counts, absence of neutrophilia, and locations and forms of

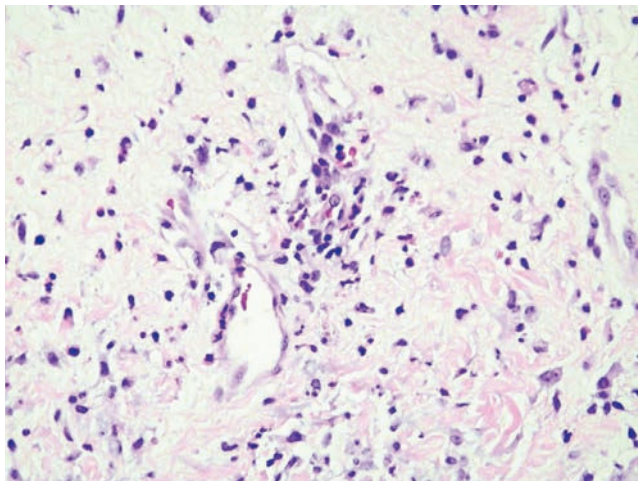

FIGURE 5: Presence of neutrophils with perivascular distribution (Hematoxylin & eosin, x400)

atypical presentation of the disease emphasize the need to investigate associated neoplasms, since these findings are uncommon in the idiopathic form.³

Sweet's syndrome generally responds well to treatment with corticosteroids, independent of the hidden malignant neo-

plasm, and treatment of the neoplasia results in complete remission of the syndrome.⁴

In the present report of the clinical and histopathological diagnosis of Sweet's syndrome, we considered it to be of paraneoplastic etiology, based on the laboratory tests and on the fact that the patient is known to have cervical neoplasia. Paraneoplastic Sweet's syndrome was then diagnosed, and treatment of this pathology was initiated. Currently in the literature, only four cases relate Sweet's syndrome to cervical cancer.^{5,6}

The preferred treatment for neoplasia associated with Sweet's syndrome is that in progress and may result in complete remission of the syndrome in the case of a solid tumor. However, a cycle of systemic corticosteroid is administered preliminarily. Systemic corticosteroids are the reference standard in the treatment of classic Sweet's syndrome, and prednisone is the most commonly used drug.⁷ Nevertheless, there is no specific guideline for the treatment of Sweet's syndrome related to malignant neoplasias.²

The diagnosis of Sweet's syndrome in patients known to have neoplasia must be promptly assessed due to the possibility of persistent, recurrent or metastatic disease.

Therefore, Sweet's syndrome may be a warning sign for the detection of undiagnosed neoplasms. The cutaneous signs offer physicians an opportunity to detect and treat incipient cancer. This article highlights the importance of the recognition of Sweet syndrome and its presentation as a paraneoplastic disease. □

REFERENCES

1. Sweet RD. An acute febrile neutrophilic dermatosis. *Br J Dermatol.* 1964;76:349-56.
2. Raza S, Kirkland RS, Patel AA, Shortridge JR, Freter C. Insight into Sweet's syndrome and associated-malignancy: a review of the current literature. *Int J Oncol.* 2013;42:1516-22.
3. Franco M, Giusti C, Malieni D, Ferrario D, Galimberti G, Parra IH, et al. Sweet's syndrome associated with neoplasms. *An Bras Dermatol.* 2006;81:473-82.
4. DeWitt CA, Buescher LS, Stone SP Cutaneous manifestations of internal malignant disease: Cutaneous paraneoplastic syndromes. In: Wolff K, Goldsmith LA., Katz SI, Gilchrist B, Paller AS, Leffell DJ, editors. *Fitzpatrick's Dermatology in General Medicine.* 5th ed. New York, NY: McGraw-Hill, 1999. p.2106-2120.
5. Culp L, Crowder S, Hatch S. A rare association of Sweet's syndrome with cervical cancer. *Gynecol Oncol.* 2004;95:396-9.
6. Cohen PR, Kurzrock R. Sweet's syndrome and cancer. *Clin Dermatol.* 1993;11:149-57.
7. Paydas S. Sweet's syndrome: a revisit for hematologists and oncologists. *Crit Rev Oncol Hematol.* 2013;86:85-95.

AUTHORS CONTRIBUTION

Daniela Gomes Cunha

ORCID 0000-0003-3841-9811

Conception and planning of the study; Elaboration and writing of the manuscript; Obtaining, analyzing and interpreting the data; Intellectual participation in propaedeutic and/or therapeutic conduct of the cases studied

Gabriella Campos-do-Carmo

ORCID 0000-0003-2258-5823

Approval of the final version of the manuscript; Critical review of the manuscript

Julia Macchione Marujo

ORCID 0000-0003-2340-3868

Elaboration and writing of the manuscript

Gustavo Costa Verardino

ORCID 0000-0002-1212-3273

Conception and planning of the study; Obtaining, analyzing and interpreting the data

How to cite this article: Cunha DG, Campos-do-Carmo G, Marujo JM, Verardino GC. Paraneoplastic Sweet's syndrome. *An Bras Dermatol.* 2018;93(4):576-8.