

Financial support

None declared.

Authors' contributions

Bárbara Vieira Granja: The study concept and design; writing of the manuscript or critical review of important intellectual content; critical review of the literature; final approval of the final version of the manuscript.

Patrícia Amoedo: The study concept and design; writing of the manuscript or critical review of important intellectual content; final approval of the final version of the manuscript.

Nuno Preto Gomes: Writing of the manuscript or critical review of important intellectual content; final approval of the final version of the manuscript.

Catarina Costa: Critical review of important intellectual content; final approval of the final version of the manuscript.

Filomena Azevedo: Intellectual participation in the propaedeutic and/or therapeutic conduct of the studied cases; critical review of the literature; final approval of the final version of the manuscript.

Sofia Magina: Intellectual participation in the propaedeutic and/or therapeutic conduct of the studied cases; critical review of the literature; final approval of the final version of the manuscript.

Conflicts of interest

None declared.

References

1. Wang D, Chong VC, Chong WS, Oon HH. A review on pityriasis rubra pilaris. *Am J Clin Dermatol.* 2018;19:377–90.

2. Gambichler T, Scheel CH, Arafat Y, Heinzer E, Noldes K, Bulic Z, et al. First onset of pityriasis rubra pilaris following SARS-CoV-2 booster vaccination: case report and review of the literature. *Dermato.* 2022;2:73–8.
3. Gambichler T. Clinical characteristics of patients with pityriasis rubra pilaris following SARS-CoV-2 vaccination. *J Eur Acad Dermatol Venereol.* 2023, <http://dx.doi.org/10.1111/jdv.19046> [Ahead of print].
4. Roenneberg S, Biedermann T. Pityriasis rubra pilaris: algorithms for diagnosis and treatment. *J Eur Acad Dermatol Venereol.* 2018;32:889–98.
5. Feldmeyer L, Mylonas A, Demaria O, Mennella A, Yawalkar N, Laffitte E, et al. Interleukin 23-Helper T Cell 17 axis as a treatment target for pityriasis rubra pilaris. *JAMA Dermatol.* 2017;153:304–8.
6. Gamonal SBL, Marques NCV, Pereira HMB, Gamonal ACC. Pityriasis rubra pilaris (type I) following administration of the BNT162b2 mRNA COVID-19 vaccine: successful treatment with ustekinumab and acitretin. *Dermatol Ther.* 2022;35:e15899.

Bárbara Vieira Granja ^{a,*}, Patrícia Amoedo ^a, Nuno Preto Gomes ^a, Catarina Costa ^b, Filomena Azevedo ^a, Sofia Magina ^{a,c}

^a Department of Dermatology and Venereology, Centro Hospitalar Universitário de São João, EPE, Porto, Portugal

^b Department of Pathology, Centro Hospitalar Universitário de São João, EPE, Porto, Portugal

^c Department of Biomedicine, Faculty of Medicine, Universidade do Porto, Porto, Portugal

* Corresponding author.

E-mail: bgranja@campus.ul.pt (B. Vieira Granja).

Received 9 June 2023; accepted 10 July 2023

<https://doi.org/10.1016/j.abd.2023.07.009>

0365-0596/ © 2024 Sociedade Brasileira de Dermatologia.

Published by Elsevier España, S.L.U. This is an open access article under the CC BY license (<http://creativecommons.org/licenses/by/4.0/>).

Successful treatment of rheumatoid neutrophilic panniculitis with tofacitinib[☆]



Dear Editor,

The Janus kinase (JAK) family of enzymes, consisting of proteins JAK1, JAK2, JAK3, and TYK2, is a group of tyrosine kinases of great importance in the intracellular signalization, which, when activated by cytokines and growth factors, act on the signal transducers and activators of transcription (STAT), allowing their dimerization and translocation to the nucleus, regulating gene expression and transcription.¹ This signaling pathway, called JAK/STAT, is related to several biological functions, such as proliferation, apoptosis, differentiation, immune regulation, and also hematopoiesis.²

JAK inhibitors (JAKi) are promising in the treatment of several rheumatological, hematological, and dermatological diseases. JAKi are small molecules capable of blocking the binding of JAK to its intracellular domain of cytokine receptors, preventing its phosphorylation and STAT dimerization, abolishing signal transduction via JAK/STAT and, consequently, inhibiting the pro-inflammatory response.³

Different JAKs can be blocked selectively or together, allowing the development of targeted treatments with fewer adverse reactions. The first JAKi approved for the treatment of autoimmune diseases was Tofacitinib, a small synthetic molecule that targets JAK1 and JAK3, with lesser action on JAK2 and TYK2. The utilization of JAKi in inflammatory and autoimmune diseases has increased over the years, used in the treatment of rheumatoid arthritis, psoriatic arthritis, systemic lupus erythematosus, dermatomyositis, ulcerative colitis, myelofibrosis, polycythemia vera, alopecia areata, vitiligo and atopic dermatitis.⁴

A 60 year-old patient with a history of seropositive rheumatoid arthritis (RA) was evaluated. She used several medication regimens and only achieved good disease control with the following regimens: etanercept, sulfasalazine and hydroxychloroquine. This treatment con-

[☆] Study conducted at the Universidade Federal de Pelotas, Pelotas, RS, Brazil.

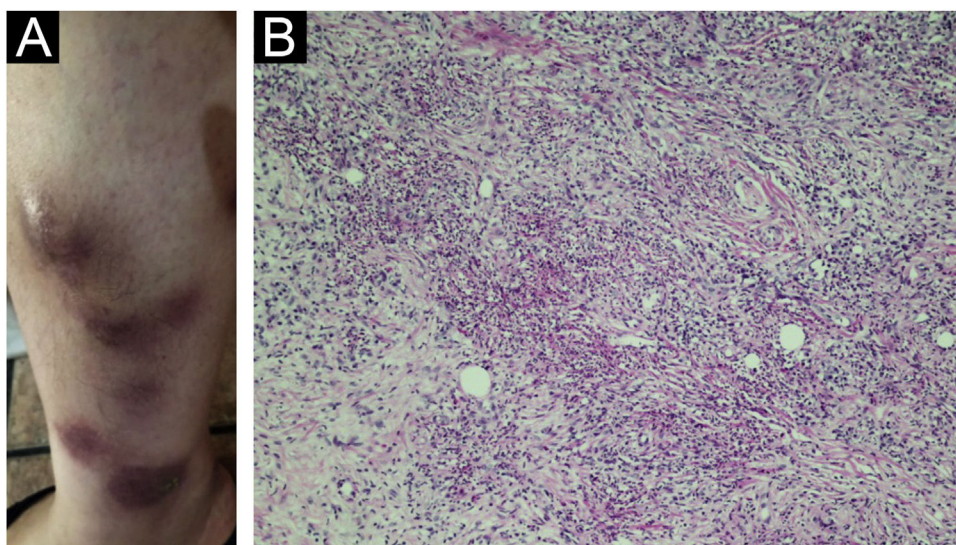

Figure 1 (A) Multiple erythematous nodules on the right leg at the onset of the presentation. (B) Neutrophil-rich infiltrate forming small abscesses in the dermis and subcutaneous tissue (Hematoxylin & eosin, $\times 200$).

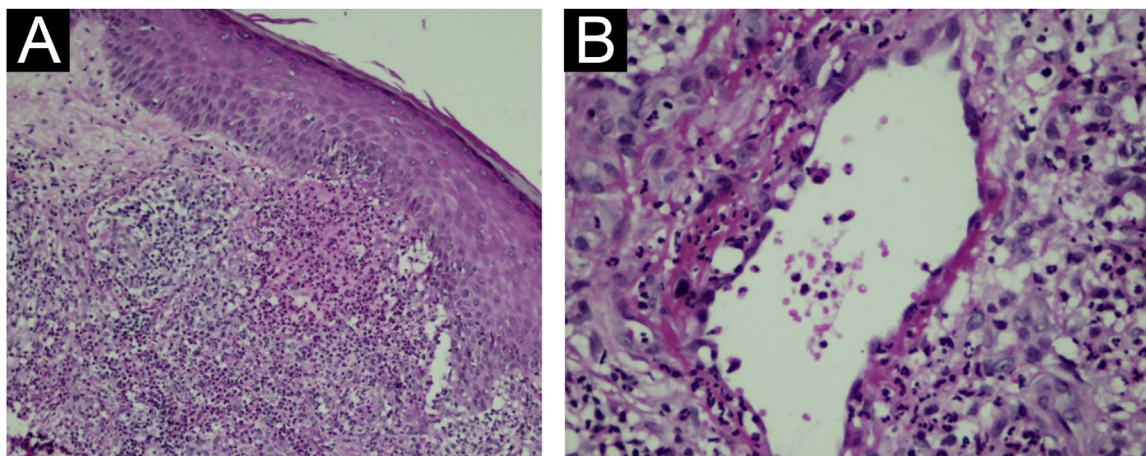

Figure 2 (A) Neutrophil accumulation in the papillary dermis (arrows; Hematoxylin & eosin, $\times 200$). (B) Vasculitis with fibrinoid necrosis of the wall and neutrophils (Hematoxylin & eosin, $\times 400$).

trolled the disease and was used for three consecutive years.

In the first half of 2020, she developed RA activity and worsening of the disease, with arthritis of the hands and wrists, and in the middle of that year she had the first cutaneous manifestations (extra-articular disease), characterized by bilateral painful nodules on the legs, some with skin surface elevation, other flat, and the clinical hypothesis of erythema nodosum was made (Fig. 1A).

The skin lesions gradually worsened, some progressing to ulceration, while others showed infiltration only, they were extremely painful, and the total of 12 lesions had a high impact on her quality of life. Cultures for fungi and mycobacteria from lesion exudate were negative on two occasions.

Two nodular lesions were biopsied and histopathology showed an infiltrate rich in neutrophils forming small diffuse abscesses in the dermis and subcutaneous tissue (Fig. 1B). Neutrophilic pustules were seen in the papillary dermis (Fig. 2A) as well as vasculitis with fibrinoid necrosis of the

vessel wall topped by neutrophils (Fig. 2B). Special stains for fungi and micobacteria were negative, so the findings were compatible with rheumatoid neutrophilic panniculitis.

The patient medication regimen was changed several times after this worsening with extra-articular manifestations. She used the following at therapeutic doses: prednisone, abatacept, colchicine, hydroxychloroquine, methotrexate, and golimumab; all without joint or skin response.

Six months ago, the therapeutic regimen was changed to tofacitinib 10mg per day, as monotherapy, and there was control of the joint disease and cutaneous manifestations (Figs. 3 and 4), with complete healing of the lesions within 120 days. The painful symptoms completely disappeared.

Neutrophilic panniculitis associated with rheumatoid arthritis (RA) is a condition described in 1988,⁵ and is less frequent than erythema nodosum associated with this rheumatological disease.⁶ It appears in long-term disease, with frequent involvement of the posterior surface of the

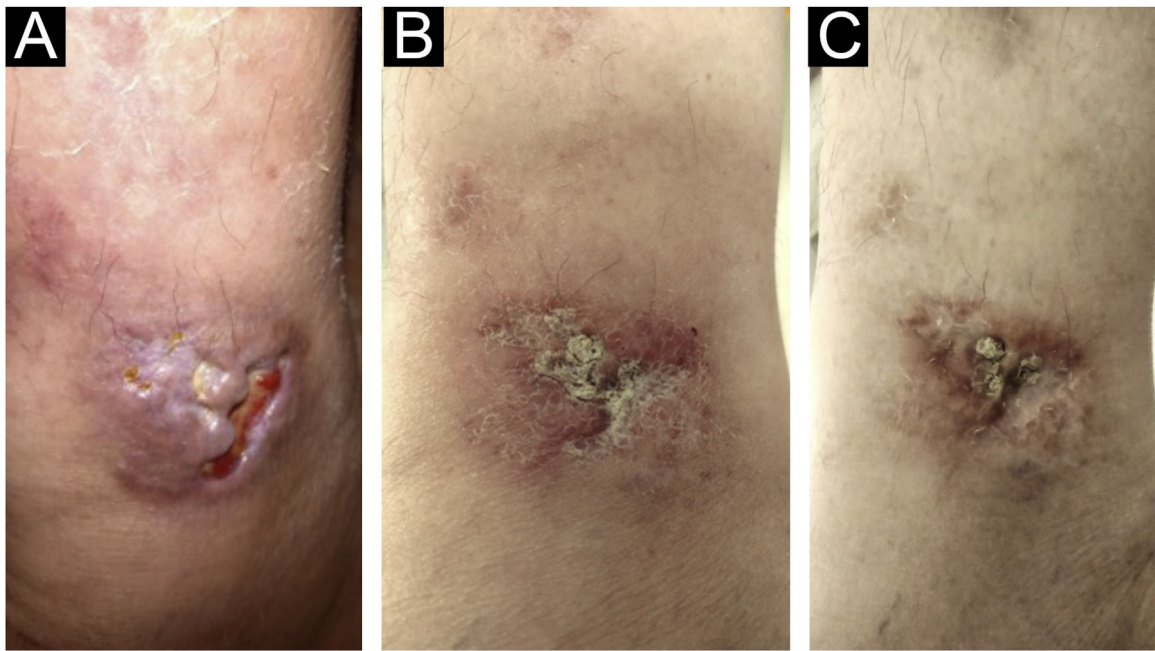

Figure 3 Therapeutic response. (A) Lesion on the right internal malleolus with infiltration, ulceration and necrosis. (B) After 60 days of treatment, showing significant reduction in infiltration and ulceration. (C) Complete resolution after 120 days.

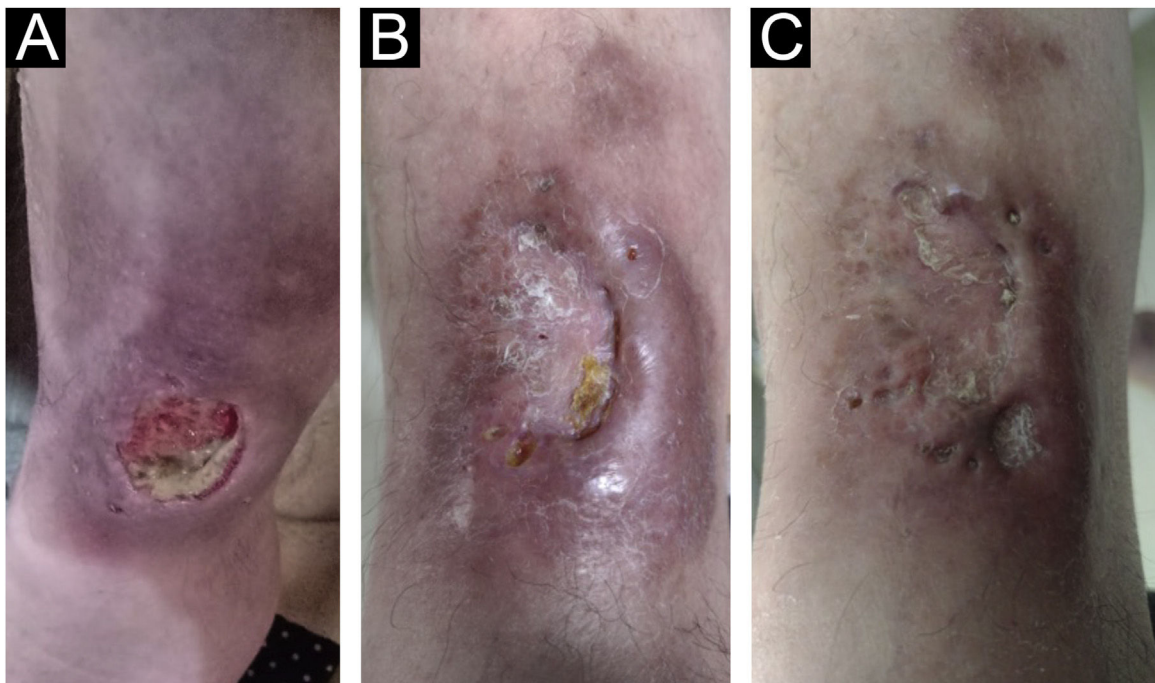

Figure 4 Therapeutic response. (A) Lesion on the left external malleolus with ulceration and infiltrated edges. (B) After 60 days of treatment, the ulceration resolved, but part of the infiltrated edge persisting. (C) Complete resolution after 120 days.

legs and with ulceration,^{5,6} similar to the present patient. This helps to differentiate it from erythema nodosum. On histopathology, there is a neutrophilic infiltrate in the hypodermis, which may be accompanied by vasculitis,⁶ as in the case described herein.

In a publication on the histopathological spectrum of skin lesions in RA, Magro et al. described three patterns: palisade granulomas, interstitial neutrophilia, and vasculopathy (lymphocytic, neutrophilic or granulomatous).⁷ Intersections between these patterns are possible, as in the

present case, with dermal and hypodermal neutrophilia, and vasculopathy.

The clinical picture described in the present patient is very rare and should be known to dermatologists, as part of the spectrum of rheumatoid neutrophilic dermatoses.⁸ Moreover, resistance to several classic RA treatments and the excellent response to tofacitinib demonstrate new uses for this emerging treatment modality, for which there are also reports of successful use in other neutrophilic dermatoses, such as pyoderma gangrenosum.⁹

Financial support

None declared.

Authors' contributions

Hiram Larangeira de Almeida Jr: Approval of the final version of the manuscript; design and planning of the study; drafting and editing of the manuscript; collection, analysis and interpretation of data; effective participation in research orientation; intellectual participation in the propaedeutic and/or therapeutic conduct of the studied cases; critical review of the literature; critical review of the manuscript.

Vitor Dias Furtado: Approval of the final version of the manuscript; design and planning of the study; drafting and editing of the manuscript; collection, analysis and interpretation of data; intellectual participation in the propaedeutic and/or therapeutic conduct of the studied cases; critical review of the literature; critical review of the manuscript.

Viviane Siena Issaacson: Approval of the final version of the manuscript; design and planning of the study; drafting and editing of the manuscript; collection, analysis and interpretation of data; intellectual participation in the propaedeutic and/or therapeutic conduct of the studied cases; critical review of the literature; critical review of the manuscript.

Ana Leticia Boff: Approval of the final version of the manuscript; design and planning of the study; drafting and editing of the manuscript; collection, analysis and interpretation of data; intellectual participation in the propaedeutic and/or therapeutic conduct of the studied cases; critical review of the literature; critical review of the manuscript.




Conflicts of interest

None declared.

References

1. Klein B, Treudler R, Simon JC. JAK-inhibitors in dermatology - small molecules, big impact? Overview of the mechanism of action, previous study results and potential adverse effects. *J Dtsch Dermatol Ges.* 2022;20:19–24.

2. Xin P, Xu X, Deng C, Liu S, Wang Y, Zhou X, et al. The role of JAK/STAT signaling pathway and its inhibitors in diseases. *Int Immunopharmacol.* 2020;80:106210.
3. Dhillon S. Tofacitinib: a review in rheumatoid arthritis. *Drugs.* 2017;77:1987–2001.
4. Fragoulis GE, McInnes IB, Siebert S, JAK-inhibitors. New players in the field of immune-mediated diseases, beyond rheumatoid arthritis. *Rheumatology (Oxford).* 2019;58 Suppl 1:i43–54.
5. Shindo H, Hide M. Neutrophilic lobular panniculitis with non-rheumatoid arthritis. *Acta Derm Venereol.* 2005;85:262–3.
6. Chan MP. Neutrophilic panniculitis: algorithmic approach to a heterogeneous group of disorders. *Arch Pathol Lab Med.* 2014;138:1337–43.
7. Magro CM, Crowson AN. The spectrum of cutaneous lesions in rheumatoid arthritis: a clinical and pathological study of 43 patients. *J Cutan Pathol.* 2003;30:1–10.
8. Sampaio AL, Bressan AL, Vasconcelos BN, Gripp AC. Skin manifestations associated with systemic diseases - Part I. *An Bras Dermatol.* 2021;96:655–71.
9. Kochar B, Herfarth N, Mamie C, Navarini AA, Scharl M, Herfarth HH. Tofacitinib for the treatment of Pyoderma Gangrenosum. *Clin Gastroenterol Hepatol.* 2019;17:991–3.

Hiram Larangeira de Almeida Junior  a,b,*
Vitor Dias Furtado  c, Viviane Siena Issaacson  d,
Ana Leticia Boff  e

^a Postgraduate Degree in Health and Behavior,
Universidade Católica de Pelotas, Pelotas, RS, Brazil

^b Department of Dermatology, Universidade Federal de Pelotas, Pelotas, RS, Brazil

^c Faculty of Medicine, Universidade Federal de Pelotas, Pelotas, RS, Brazil

^d Private Practice, Pelotas, RS, Brazil

^e Santa Casa de Misericórdia de Porto Alegre, Porto Alegre, RS, Brazil

* Corresponding author.

E-mail: hiramalmeidajr@hotmail.com
(H.L. Almeida Junior).

Received 1 April 2023; accepted 11 May 2023

<https://doi.org/10.1016/j.abd.2023.05.010>
0365-0596/ © 2024 Sociedade Brasileira de Dermatologia.
Published by Elsevier España, S.L.U. This is an open access article under the CC BY license (<http://creativecommons.org/licenses/by/4.0/>).

Terbinafine as a successful treatment in primary cutaneous aspergillosis*



Dear Editor,

Aspergillus is a ubiquitous saprophytic mold in nature and is commonly found in soil water and decaying vegetation. The

most common human pathogens include *A. fumigatus* (85%), *A. flavus* (5%–10%) and *A. niger* (2%–3%).¹

Aspergillosis usually occurs in immunocompromised hosts. Primary cutaneous aspergillosis (PCA) is a rare but life-threatening invasive fungal infection of the skin caused by *Aspergillus*. Due to its clinical heterogeneity, clinical suspicion should be high in immunosuppressed patients.¹

The literature is replete with reports of PCA, however there is not a single reported case treated with terbinafine in monotherapy.

A 74-year-old man presented for evaluation of a mass in his right leg for a year. He had been under tacrolimus, prednisone, and mycophenolate mofetil treatment since 2012 because of a renal transplant. The patient denied any pre-

* Study conducted at the Department of Dermatology, Hospital Universitario Virgen de Valme, Sevilla, Spain.