

Figure 3 Genetic detection. Sanger sequencing of peripheral blood revealing a novel heterozygous splicing mutation c.1840-1G>A in intron 19 of *ATP2C1* in the patient, and a wild-type sequence in his parents.

References

1. Yang L, Zhang Q, Zhang S, Liu Y, Liu Y, Wang T. Generalized Hailey-Hailey disease: novel splice-site mutations of *ATP2C1* gene in Chinese population and a literature review. *Mol Genet Genomic Med.* 2021;9:e1580.
2. Li X, Zhang D, Ding J, Li L, Wang Z. Identification of *ATP2C1* mutations in the patients of Hailey-Hailey disease. *BMC Med Genet.* 2020;21:120.
3. Deng H, Xiao H. The role of the *ATP2C1* gene in Hailey-Hailey disease. *Cell Mol Life Sci.* 2017;74:3687–96.
4. Li F, Zhang Y, Li Q, Li H, Zhu X, Wang M. Condylomata acuminata in a case of Hailey-Hailey disease with a novel mutation. *J Dtsch Dermatol Ges.* 2021;19:454–5.
5. Rogner DF, Lammer J, Zink A, Hamm H. Darier and Hailey-Hailey disease: update 2021. *J Dtsch Dermatol Ges.* 2021;19:1478–501.

Yao Zhu , Yi-Ming Fan , Yan-Xia Cai *, Yong-Hua Chen , Fang Qiu

Department of Dermatology, Affiliated Hospital of Guangdong Medical University, Zhanjiang, Guangdong, China

* Corresponding author.

E-mail: 15816098248@163.com (Y. Cai).

Received 8 November 2022; accepted 16 December 2022

<https://doi.org/10.1016/j.abd.2022.12.011>

0365-0596/ © 2024 Published by Elsevier España, S.L.U. on behalf of Sociedade Brasileira de Dermatologia. This is an open access article under the CC BY license (<http://creativecommons.org/licenses/by/4.0/>).

Amelanotic melanoma with neural lesion simulating leprosy*

Dear Editor,

Amelanotic/hypomelanotic melanoma (AHM) is a subtype of cutaneous melanoma with little or no pigment on macro-



scopic inspection and dermoscopic evaluation, or absence of melanin on histopathology. It is a rare entity, with variable frequency, between 0.4% and 27.9%, but possibly underestimated.¹

The absence of pigmentation and clinical criteria for suspected melanoma, and the morphological variability of AHM possibly lead to erroneous and late diagnosis.^{1,2} AHM can mimic a variety of benign and malignant diseases of different etiologies, whether inflammatory or infectious, in addition to neoplasias.^{1,2}

An 81-year-old woman was referred with suspected leprosy due to loss of strength and dropping of her left hand two months before and asymptomatic lesions on her left

* Study conducted at the Division of Dermatology, Hospital das Clínicas, Faculty of Medicine, Universidade de São Paulo, Ribeirão Preto, SP, Brazil.

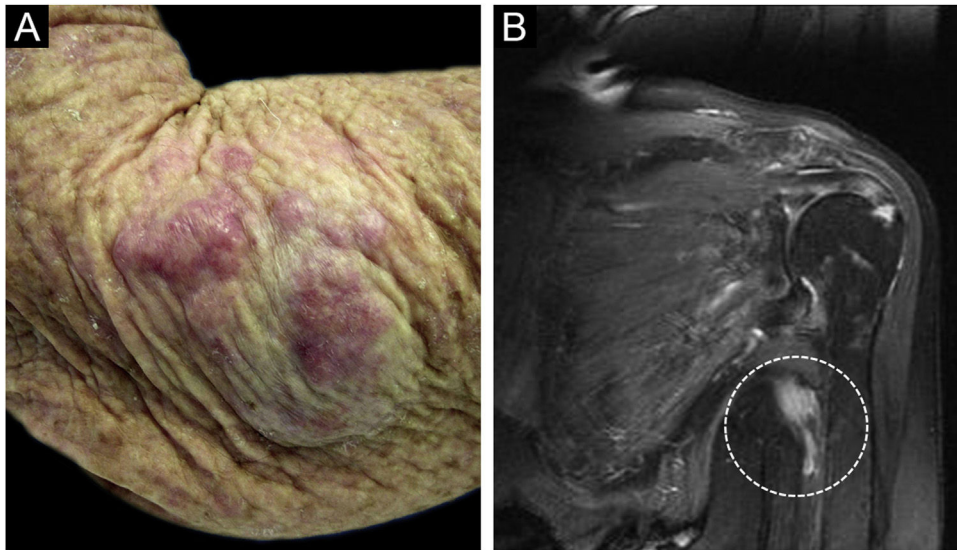

Figure 1 (A) Shiny pink nodules and papules in the left elbow area, representing and in-transit metastases; (B) Magnetic resonance imaging showing a nodular image next to the left axillary vascular-nervous bundle, suggestive of neoplasm.

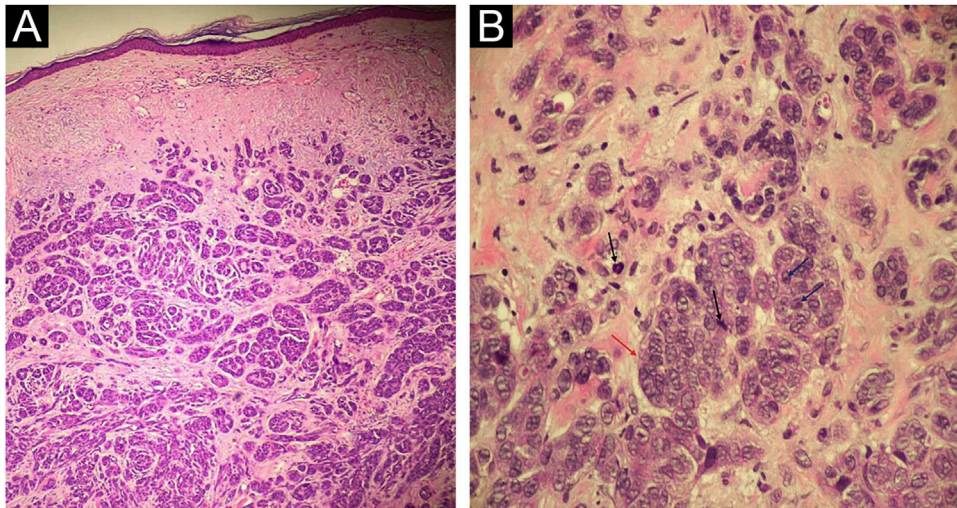

Figure 2 (A) Neoplasm consisting of basophilic cells, forming well-developed nests and masses that infiltrate the dermis, without affecting the epidermis (Hematoxylin & eosin, $\times 40$ and $\times 100$); (B) Cells with eosinophilic cytoplasm and pleomorphic nuclei, vesicular chromatin (red arrow), evident nucleoli (blue arrows) and frequent atypical mitoses (black arrows); (Hematoxylin & eosin, $\times 40$ and $\times 100$).

elbow three years before. The examination showed a group of pink papules and nodules, slightly shiny, not adhered to deeper planes, with polymorphic vessels on dermoscopy, on the side of the elbow (Fig. 1A); a deficit in arm abduction and extension of the left elbow, wrist and fingers; and a palpable 5-cm mass in the left armpit. Magnetic resonance imaging showed an expansive lesion involving the left axillary vascular-nervous bundle (Fig. 1B); electroneuromyography showed severe damage to the radial nerve. Histopathological analysis showed lentiginous proliferation of atypical melanocytes, arranged in confluent nests in the epithelium and in pagetoid migration to the upper layers of the epidermis. The dermis was infiltrated by a neoplasm of pleomorphic cells with vesicular nuclei and basophilic cyto-

plasm with evident nucleoli, arranged in nests and blocks, compatible with nodular melanoma of the skin (Fig. 2), presenting satellite, and in-transit metastases in the left arm. Regional metastasis was confirmed by biopsy of the mass involving the left axillary neurovascular bundle, thus defining the initial staging in TxN3cM1. Immunohistochemistry was positive for S100, CEA, and Melan-A (Fig. 3), and negative for HMB-45 and tyrosinase. Treatment with interferon was started (3,000,000 IU, three times a week), axillary radiotherapy was refused by family members, and survival was ten months.

Clinically, red, pink or erythematous lesions represent almost 70% of AHMs, but they may be normochromic.¹ The papulonodular form predominated in 58% of cases.¹ Among

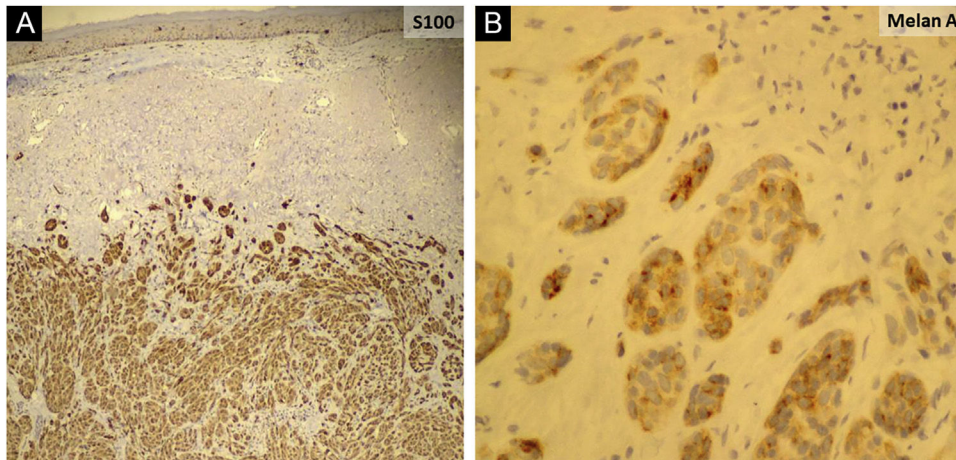

Figure 3 Immunohistochemistry revealing positive staining for S100 (A) and Melan-A (B).

other clinical forms of AHM, there is the erythematous macule with epidermal changes on skin exposed to the sun, and the normochromic dermal plaque without epidermal changes.³ All histopathological subtypes can be found among AHMs: nodular, acral lentiginous and subungual, superficial spreading and lentigo maligna.^{1–4}

Despite the absence of melanin-containing structures, in some cases, it is possible to observe residual pigmentation and a vascular pattern on dermoscopy, not perceptible to the naked eye.^{1,5} Different vascular morphologies have been recognized in AHMs: irregular linear, serpentine (polymorphic), dotted and staple-shaped vessels, as well as milky-red areas, and white structures and lines.⁵ However, the vascular pattern in association with the history and clinical findings, and particularly the histopathological and immunohistochemical analyses are necessary for diagnosis.¹

Female gender, nodular and unclassified histopathological subtypes, increased Breslow thickness, presence of mitoses, severe solar elastosis, and absence of coexisting nevus have been associated with AHM.² The presence of mitoses, regardless of Breslow thickness, suggests that AHMs may grow more quickly presenting more advanced tumor stages and shorter survival, when compared to pigmented melanoma.² Notably, patients with AHMs were more likely to be misdiagnosed compared to those with pigmented melanomas.⁴ These aspects require a high index of suspicion to potentially minimize late diagnosis at advanced stages of the disease.

Financial support

None declared.

Authors' contributions

Andrezza Telles Westin: Design and planning of the study; data collection, or analysis and interpretation of data; drafting and editing of the manuscript or critical review

of intellectual content; collection, analysis and interpretation of data; intellectual participation in the propaedeutic and/or therapeutic conduct of the studied case; approval of the final version of the manuscript.

Sebastião Antônio de Barros Junior: Data collection, or analysis and interpretation of data; collection, analysis and interpretation of data; approval of the final version of the manuscript.



Cacilda da Silva Souza: Design and planning of the study; data collection, or analysis and interpretation of data; drafting and editing of the manuscript or critical review of intellectual content; collection, analysis and interpretation of data; intellectual participation in the propaedeutic and/or therapeutic conduct of the studied case; critical review of the literature; approval of the final version of the manuscript.

Conflicts of interest

None declared.

References

- Gong HZ, Zheng HY, Li J. Amelanotic melanoma. *Melanoma Res.* 2019;29:221–30.
- Thomas NE, Krickler A, Waxweiler WT, Dillon PM, Busman KJ, From L, et al. Genes, Environment, and Melanoma (GEM) Study Group. Comparison of clinicopathologic features and survival of histopathologically amelanotic and pigmented melanomas: a population-based study. *JAMA Dermatol.* 2014;150:1306–14.
- Adler MJ, White CR Jr. Amelanotic malignant melanoma. *Semin Cutan Med Surg.* 1997;16:122–30.
- Strazzulla LC, Li X, Zhu K, Okhovat JP, Lee SJ, Kim CC. Clinicopathologic, misdiagnosis, and survival differences between clinically amelanotic melanomas and pigmented melanomas. *J Am Acad Dermatol.* 2019;80:1292–8.
- Dawood S, Altayeb A, Atwan A, Mills C. Dermoscopic features of amelanotic and hypomelanotic melanomas: a review of 49 cases. *Dermatol Pract Concept.* 2022;12:e2022060.

Andrezza Telles Westin ^a,
 Sebastião Antônio de Barros Junior ^{a,b},
 Cacilda da Silva Souza ^{a,*}

^a Division of Dermatology, Department of Internal Medicine, Faculty of Medicine, Universidade de São Paulo, Ribeirão Preto, SP, Brazil

^b Department of Pathology and Forensic Medicine, Faculty of Medicine, Universidade de São Paulo, Ribeirão Preto, SP, Brazil

* Corresponding author.

E-mail: cssouza@fmrp.usp.br (C.S. Souza).

Received 3 September 2022; accepted 14 December 2022

<https://doi.org/10.1016/j.abd.2022.12.012>

0365-0596/ © 2024 Sociedade Brasileira de Dermatologia.

Published by Elsevier España, S.L.U. This is an open access article under the CC BY license (<http://creativecommons.org/licenses/by/4.0/>).

Autosomal dominant monilethrix with incomplete penetrance due to a novel *KRT86* mutation in a Chinese family[☆]

Dear Editor,

Monilethrix (OMIM 158000), also known as beaded hair, is a rare hereditary hair disorder, characterized by abnormal hair shafts with periodic nodes and internodes, hair fragility, follicular hyperkeratosis, and sparseness of hair.¹ Classically, it is caused by autosomal dominant mutations in basic hair keratin genes *KRT86*, *KRT83* and *KRT81*.² Rarely, an autosomal recessive mutation in the *DSG4* gene may contribute to the disease.³ Here, we present a two-generation Chinese family with autosomal dominant monilethrix due to a novel heterozygous missense mutation in *KRT86* (c.1226T>C, p.Leu409Pro).

The proband (II-2) was a 30-year-old woman. She developed sparse, short, and fragile hairs with alopecia since infancy (Fig. 1A). There were numerous keratotic follicular papules on her occipital area (Fig. 1B). The secondary hair, eyebrow, eyelashes, fingernails, and systemic examination were all normal. Dermoscopic examination showed typical beading and nodes (Fig. 1C). Under light microscopy, the hair shaft showed characteristic elliptical nodes and intermittent constrictions (Fig. 2A). Scanning electron microscopy

revealed that cylindrical hair had a segmental structure with periodic nodules and narrow parts: width of the nodules was 0.09–0.11 mm and width of the constriction was 0.05–0.08 mm. The parallel longitudinal ridge and groove could be seen on the surface similar to the bark-like appearance, and an erosion-like structure appeared on the cross-section (Fig. 2B). Histopathological examination of the affected scalp showed hyperkeratosis, decreased hair follicle density, infiltration of chronic inflammatory cells around the follicular unit with plugging (Fig. 3).

Her father aged 58 years also had noticeable hair loss with less marked follicular papules (Fig. 4A–B). Dermoscopy revealed hair fragility and breakage (Fig. 4C). Her younger brother aged 17 years was born with full hair and seemed to have a normal hair appearance, while his hairs were also coarse and lusterless with slight follicular hyperkeratosis on the scalp. Dermoscopy revealed apparent moniliform hair. Her mother had normal hair on clinical and dermoscopic examination.

After obtaining written informed consent, peripheral blood samples were taken from the family for Whole-Exome Sequencing (WES). The WES result showed a novel heterozygous missense mutation (c.1226T>C, p.Leu409Pro) in exon 7 of the *KRT86* gene in all three affected family members (Fig. 5), which resulted in a leucine to proline substitution.

Monilethrix is a structural defect of the hair shaft, usually caused by mutations in genes encoding hair keratins. *KRT86* and *KRT81* are the most common involved genes.⁴ In the present study, the identified mutation c.1226T>C in

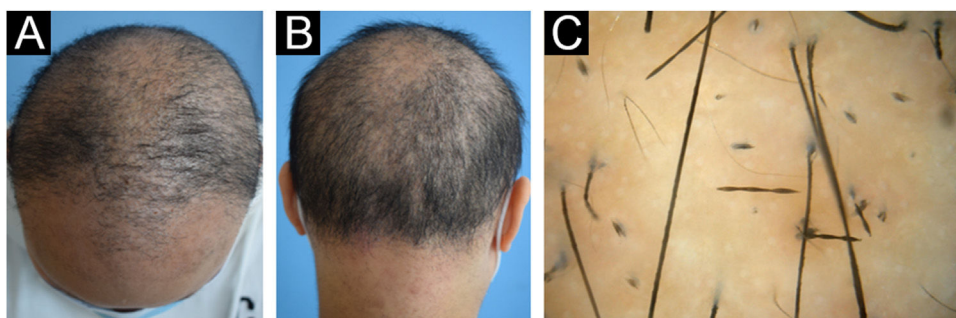

Figure 1 Clinical features and dermoscopy of the proband. The proband exhibited sparse hair (A) and follicular hyperkeratosis (B). Dermoscopy of the proband showed typical beading and nodes (C).

[☆] Study conducted at the Department of Dermatology, Zhejiang University School of Medicine Second Affiliated Hospital, Hangzhou, Zhejiang, China.