


Andrezza Telles Westin ^a,
 Sebastião Antônio de Barros Junior ^{a,b},
 Cacilda da Silva Souza ^{a,*}

^a Division of Dermatology, Department of Internal Medicine, Faculty of Medicine, Universidade de São Paulo, Ribeirão Preto, SP, Brazil

^b Department of Pathology and Forensic Medicine, Faculty of Medicine, Universidade de São Paulo, Ribeirão Preto, SP, Brazil

* Corresponding author.

E-mail: cssouza@fmrp.usp.br (C.S. Souza).

Received 3 September 2022; accepted 14 December 2022

<https://doi.org/10.1016/j.abd.2022.12.012>

0365-0596/ © 2024 Sociedade Brasileira de Dermatologia.

Published by Elsevier España, S.L.U. This is an open access article under the CC BY license (<http://creativecommons.org/licenses/by/4.0/>).

Autosomal dominant monilethrix with incomplete penetrance due to a novel *KRT86* mutation in a Chinese family[☆]

Dear Editor,

Monilethrix (OMIM 158000), also known as beaded hair, is a rare hereditary hair disorder, characterized by abnormal hair shafts with periodic nodes and internodes, hair fragility, follicular hyperkeratosis, and sparseness of hair.¹ Classically, it is caused by autosomal dominant mutations in basic hair keratin genes *KRT86*, *KRT83* and *KRT81*.² Rarely, an autosomal recessive mutation in the *DSG4* gene may contribute to the disease.³ Here, we present a two-generation Chinese family with autosomal dominant monilethrix due to a novel heterozygous missense mutation in *KRT86* (c.1226T>C, p.Leu409Pro).

The proband (II-2) was a 30-year-old woman. She developed sparse, short, and fragile hairs with alopecia since infancy (Fig. 1A). There were numerous keratotic follicular papules on her occipital area (Fig. 1B). The secondary hair, eyebrow, eyelashes, fingernails, and systemic examination were all normal. Dermoscopic examination showed typical beading and nodes (Fig. 1C). Under light microscopy, the hair shaft showed characteristic elliptical nodes and intermittent constrictions (Fig. 2A). Scanning electron microscopy

revealed that cylindrical hair had a segmental structure with periodic nodules and narrow parts: width of the nodules was 0.09–0.11 mm and width of the constriction was 0.05–0.08 mm. The parallel longitudinal ridge and groove could be seen on the surface similar to the bark-like appearance, and an erosion-like structure appeared on the cross-section (Fig. 2B). Histopathological examination of the affected scalp showed hyperkeratosis, decreased hair follicle density, infiltration of chronic inflammatory cells around the follicular unit with plugging (Fig. 3).

Her father aged 58 years also had noticeable hair loss with less marked follicular papules (Fig. 4A–B). Dermoscopy revealed hair fragility and breakage (Fig. 4C). Her younger brother aged 17 years was born with full hair and seemed to have a normal hair appearance, while his hairs were also coarse and lusterless with slight follicular hyperkeratosis on the scalp. Dermoscopy revealed apparent moniliform hair. Her mother had normal hair on clinical and dermoscopic examination.

After obtaining written informed consent, peripheral blood samples were taken from the family for Whole-Exome Sequencing (WES). The WES result showed a novel heterozygous missense mutation (c.1226T>C, p.Leu409Pro) in exon 7 of the *KRT86* gene in all three affected family members (Fig. 5), which resulted in a leucine to proline substitution.

Monilethrix is a structural defect of the hair shaft, usually caused by mutations in genes encoding hair keratins. *KRT86* and *KRT81* are the most common involved genes.⁴ In the present study, the identified mutation c.1226T>C in

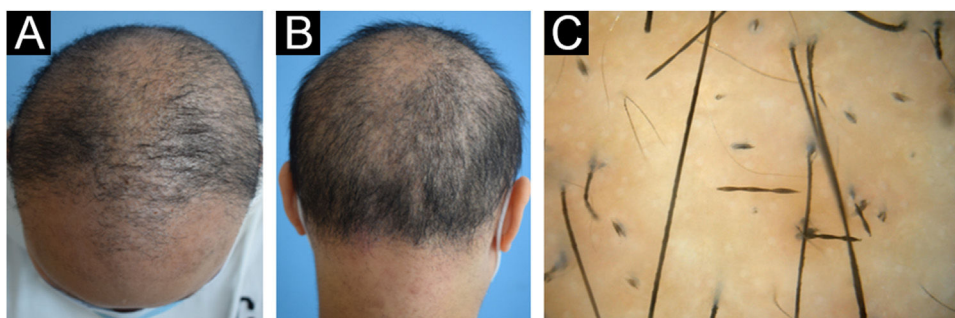

Figure 1 Clinical features and dermoscopy of the proband. The proband exhibited sparse hair (A) and follicular hyperkeratosis (B). Dermoscopy of the proband showed typical beading and nodes (C).

[☆] Study conducted at the Department of Dermatology, Zhejiang University School of Medicine Second Affiliated Hospital, Hangzhou, Zhejiang, China.



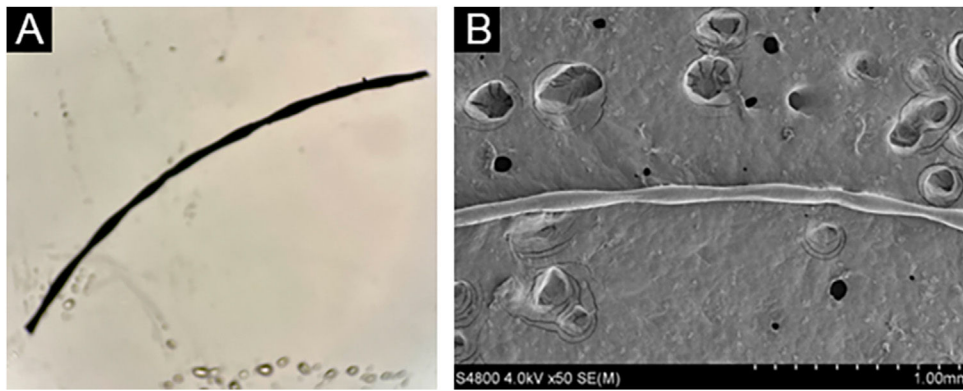

Figure 2 Microscopy and scanning electron microscopy of the proband. (A) Light microscopic showed characteristic elliptical nodes and intermittent constriction. (B) Scanning electron microscopy revealed that cylindrical hair had a segmental structure with periodic nodules and narrow parts.

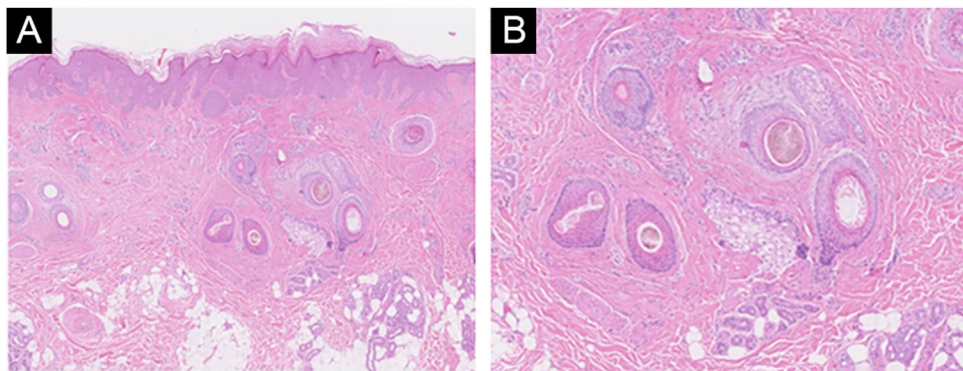

Figure 3 Histologic feature of the proband. Histopathology examination of the affected scalp showed hyperkeratosis, decreased hair follicle density, infiltration of chronic inflammatory cells around the follicular orifice with plugging (Hematoxylin & eosin, [A]×50, [B]×100).

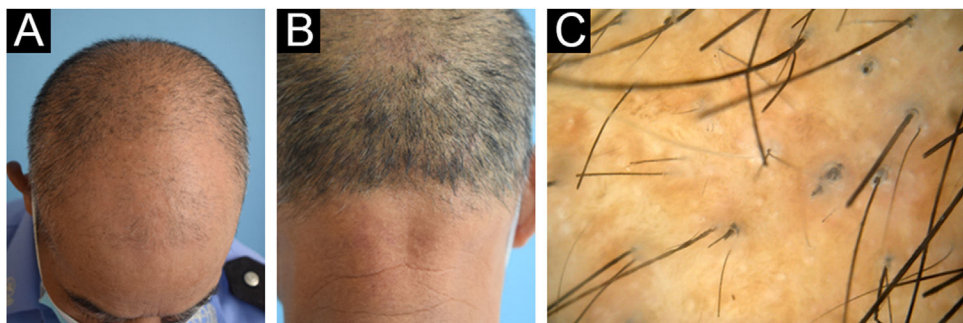

Figure 4 Clinical features and dermoscopy of the father's patient. The father exhibited sparse hair (A) without follicular hyperkeratosis (B). Dermoscopy of the father revealed hair fragility and breakage (C).

KRT86 leads to the substitution of leucine to proline, thereby affecting the keratin intermediate filament assembly and stability. The variant has not been reported previously in the literature database or in the ClinVar database. To our knowledge, this is also the first time that this mutation has been demonstrated causing monilethrix, which extends the spec-

trum of *KRT86* mutations. However, the precise mechanisms for the monileform hair remain to be elucidated. Incomplete penetrance was a striking feature of this family. Among affected family members severity of the phenotype may vary from extreme alopecia to normal hair appearance.⁵ In our study, we presented a monilethrix family in which

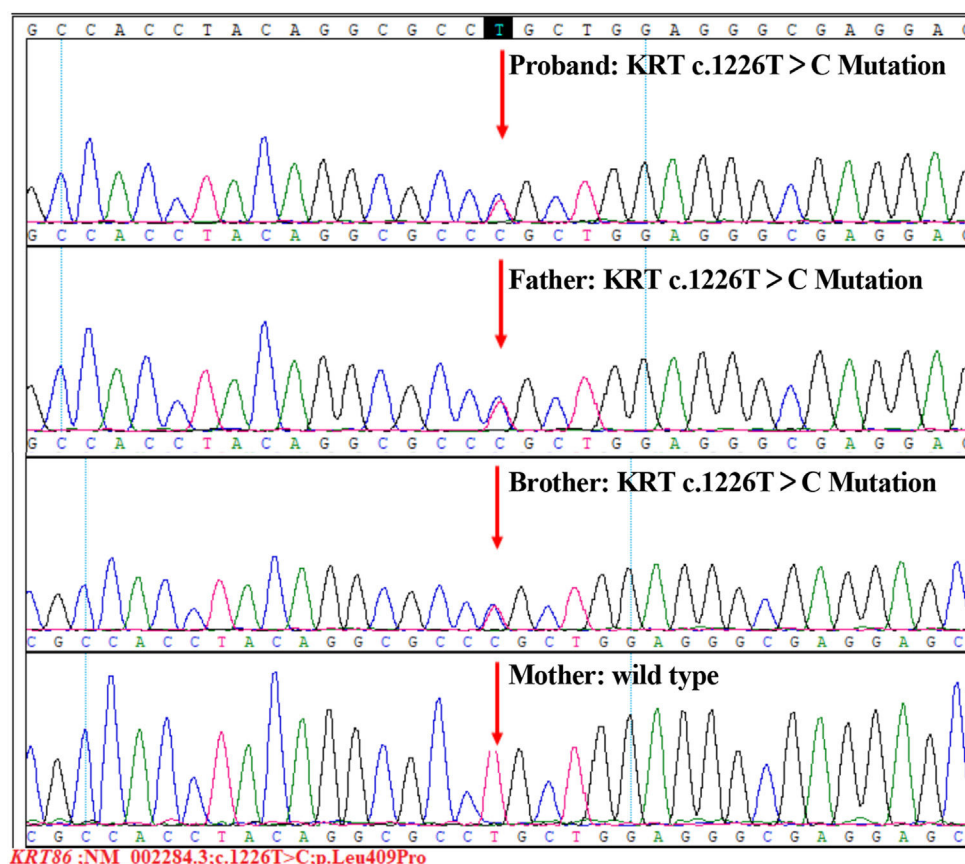

Figure 5 The sequence of the heterozygous mutation in *KRT86* gene. The proband, her father and her brother all had a heterozygous T to C mutation (c.1226T>C, p.Leu409Pro) in the exon 7 of *KRT86*. The sequence of mother was normal.

two members presented hair loss, and one was clinically unremarkable. The dermoscopy confirmed moniliform hairs in this family member. These findings support the clinical variability in monilethrix.

In summary, we presented here a new mutation c.1226T>C in exon 7 of *KRT86* in a two-generation Chinese family with monilethrix.

Financial support

This research was funded by the Natural Science Foundation of China (n^o 82103754).

Authors' contributions

Ru Dai: Made substantial contributions to the design of the manuscript, acquisition, analysis and interpretation of data; Draft and submit the manuscript; Read and approved the final manuscript.

Tingting Wang: Had been involved in the design and revision of the manuscript; Acquisition, analysis and interpretation of data; Read and approved the final manuscript.

Xianjie Wu: Reviewed the histologic, dermoscopic and scanning electron microscopic images; Reviewed the final manuscript and gave the final approved of the version to be submitted.

Conflicts of interest

None declared.

References

1. Winter H, Rogers MA, Langbein L, Stevens HP, Leigh IM, Labrèze C, et al. Mutations in the hair cortex keratin hHb6 cause the inherited hair disease monilethrix. *Nat Genet.* 1997;16:372–4.
2. Shimomura Y. Congenital hair loss disorders: rare, but not too rare. *J Dermatol.* 2012;39:3–10.
3. Zhou C, Wang P, Yang D, Liao W, Guo Q, Li J, et al. Autosomal recessive monilethrix: novel variants of the DSG4 gene in three Chinese families. *Mol Genet Genomic Med.* 2022;10:e1889.
4. Horev L, Djabali K, Green J, Sinclair R, Martinez-Mir A, Ingber A, et al. De novo mutations in monilethrix. *Exp Dermatol.* 2003;12:882–5.

5. De Cruz R, Horev L, Green J, Babay S, Sladden M, Zlotogorski A, et al. A novel monilethrix mutation in coil 2A of KRT86 causing autosomal dominant monilethrix with incomplete penetrance. *Br J Dermatol.* 2012;166:20–6.

Ru Dai , Tingting Wang , Xianjie Wu *

Department of Dermatology, Zhejiang University School of Medicine Second Affiliated Hospital, Hangzhou, Zhejiang, China

* Corresponding author.

E-mail: wuxianjie@zju.edu.cn (X. Wu).

Received 26 October 2022; accepted 3 December 2022

<https://doi.org/10.1016/j.abd.2022.12.010>

0365-0596/ © 2024 Sociedade Brasileira de Dermatologia.

Published by Elsevier España, S.L.U. This is an open access article under the CC BY license (<http://creativecommons.org/licenses/by/4.0/>).

Dermoscopy of nasal and auricular gouty tophi*



Dear Editor,

A 62-year-old male hypertensive patient, a former alcoholic, suffering from gout for approximately 20 years and undergoing irregular treatment with allopurinol and colchicine, presented with a firm and painless nodular lesion on the nasal dorsum for one year, which progressed with ulceration. On dermatological examination, yellowish papules on the ear helices (Fig. 1) and increased volume in the joints of the hands, elbows, knees and feet were also observed. Dermoscopy of the nasal lesion showed a central amorphous white area, and yellowish areas interspersed with shiny white polymorphic structures on the periphery of the lesion, in addition to diffuse erythema and peripheral branched vessels (Fig. 2). Dermoscopic examination of the helix lesions showed, predominantly, aggregated yellowish-white globular structures (Fig. 3), with branched vessels crossing the lesion and on its periphery (Fig. 3A). In other lesions of the right helix, unlike the previous findings, an amorphous yellowish-white area was observed (Fig. 4A) or an amorphous

yellowish-white background with blurred branched vessels scattered over the lesion (Fig. 4B-C). Also in the same location, a lesion with an amorphous white area, a yellowish center and peripheral diffuse erythema could be observed, similar to the nasal lesion (Fig. 4D). The laboratory tests showed the patient had anemia and elevated inflammatory markers, reduced renal function and elevated serum uric acid levels (7.8 mg/dL, RV: 3.5–7.2 mg/dL). However, urinary uric acid was within normal range (378.4 mg/24h – RV: 250 to 750 mg/24h). Histopathological examination of the lesion on the nasal dorsum showed amorphous or crystalloid eosinophilic deposits in the dermis with a needle-like appearance, corresponding to aggregates of monosodium urate crystals, surrounded by a granulomatous inflammatory infiltrate, compatible with the diagnosis of gouty tophus (Fig. 5).

Discussion

Gout is the most common inflammatory arthritis and is caused by the deposit of monosodium urate crystals in the joints.¹ Gouty tophus, the accumulation of these crystals in soft tissues, is the characteristic clinical manifestation

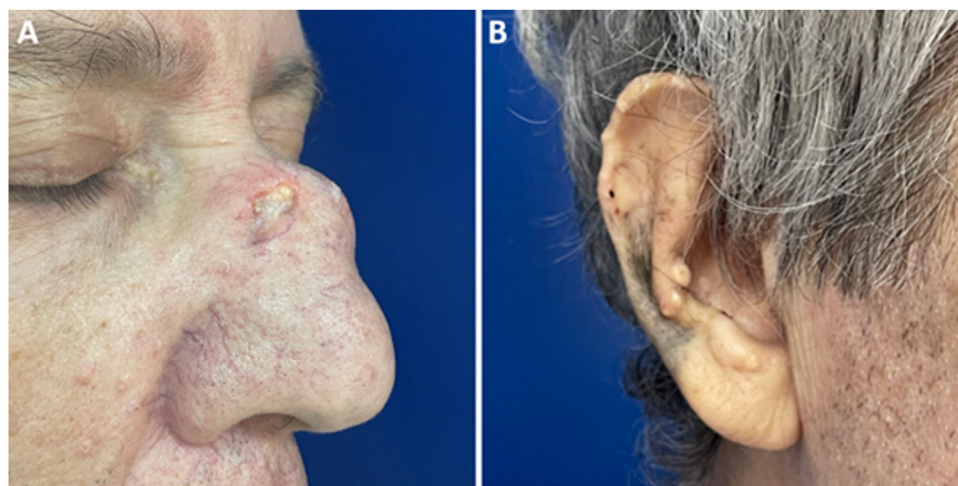

Figure 1 Clinical aspect of gouty tophi. Ulcerated nodular lesion on the nasal dorsum (A) and yellowish papules on the right ear (B).

* Study conducted at the Hospital do Servidor Público Estadual, São Paulo, SP, Brazil.