# Congenital smooth muscle hamartoma\*

Luana Rocco Pereira Copi<sup>1,2</sup> Thaís de Freitas Peraro<sup>3</sup> Igor Copi<sup>2,4</sup> Adriana Cristina Caldas<sup>5</sup>

## DOI: http://dx.doi.org/10.1590/abd1806-4841.20198249

#### Dear Editor,

Congenital smooth muscle hamartoma is defined as a rare asymptomatic benign skin defect detected in newborns and young children. Clinically it manifests as a hyperpigmented or skin-colored plaque where prominent vellus hairs may be observed.<sup>1,2</sup> The condition is characterized by the proliferation of smooth muscle bundles in the dermis, which can reach the hypodermis where a connection to the hair follicle may occur.<sup>1,3</sup> Due to its atypical manifestation, it may be confused with other cutaneous diseases, thus histological confirmation is necessary.1-5

A 56-day-old Caucasian girl from São José do Rio Preto - SP, born with 33 weeks due to a cesarean twin birth, presented with a brownish macula in the posterior region of the right thigh that had appeared 19 days after birth. Physical examination revealed a hyperchromic plaque with discreet palpation, regular contours and absence of hair. Rubbing the lesion produced a transient erythema suggesting a pseudo-Darier's sign (Figure 1). Initially, the diagnostic hypotheses included: solitary mastocytoma, Becker's nevus, pilar leiomyoma, and smooth muscle hamartoma. We performed an ultrasound of the soft parts of the lesion that revealed a discrete obliteration of skin and subcutaneous cellular tissue, and absence of changes in the musculature. No images suggesting cystic or sol-

### Received 01 March 2018

- Accepted 05 August 2018. Work conducted at the Faculdade de Medicina FACERES, São José do Rio Preto, (SP), Brazil.
  - Financial support: None. Conflict of interest: None.
- Discipline of Medical Mentoring VIII, Faculdade de Medicina FACERES, São José do Rio Preto, (SP), Brazil. Discipline of Medical Abilities, Faculdade de Medicina FACERES,
- São José do Rio Preto, (SP), Brazil.
- Medical School Student, Faculdade de Medicina FACERES, São José do Rio Preto, (SP), Brazil.
- do Kio Freto, (SF), Brazil. Discipline of Medical Mentoring IV, Faculdade de Medicina FACERES, São José do Rio Preto, (SP), Brazil. Outpatient Clinic of Dermatoscopy, Faculdade de Medicina de São José do Rio Preto, São José do Rio Preto, (SP), Brazil.

MAILING ADDRESS: Luana Rocco Pereira Copi E-mail: luannarocco@gmail.com

©2019 by Anais Brasileiros de Dermatologia

CC BY-NC

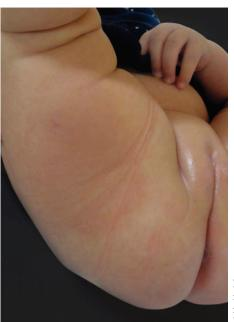

FIGURE 1: Ervthema arising after rubbing of the lesion

id lesions were detected and no alterations of structures visualized by Doppler were observed. An incisional biopsy was performed, which revealed a proliferation of smooth muscle bundles that were randomly arranged in the reticular dermis. We did not observe atypia or inflammatory activity and the histological findings were compatible with congenital smooth muscle hamartoma (Figure 2). Additionally, immunohistochemical tests revealed that the smooth muscle was positive for actin (Figure 3).

According to the literature, congenital smooth muscle hamartoma is a rare malformation with a higher prevalence in males that mainly affects the lumbosacral region, although it may also occur in the trunk, arms, thighs and buttocks.<sup>2,3,4</sup> In view of this fact, this case is even rarer, since the patient was female and the lesion appeared on her thigh.

The diagnosis of congenital smooth muscle hamartoma is complex due to the clinical similarity with other diseases, such as Becker's nevus, pilar leyomioma, solitary mastocytoma, among others.<sup>1,2,3</sup> The histological and immunohistochemical examinations were necessary for a definite diagnosis. Becker's nevus is a benign tumor acquired by the smooth muscle that also presents muscle bundle hyperplasia, but an increase in the number of melanocytes, an enlargement of papillary cones and acanthosis is observed throughout the epidermis.3 Due to the histological similarity with smooth muscle hamartoma, a thorough medical history is necessary to distinguish the two conditions: Becker's nevus is not congenital, presents hypertrichosis and is typically located on shoulders and thorax.

Another differential diagnosis is the pilar leiomyoma, which presents a grouped proliferation of muscle bundles between the collagen fibers. The incisional biopsy preformed in our patient revealed smooth muscle bundles randomly arranged in the dermis, which is characteristic of smooth muscle hamartoma.

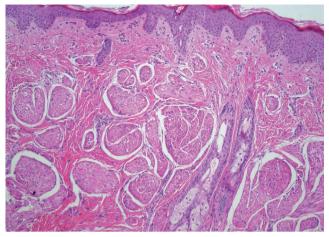

FIGURE 2: Dermal proliferation of well differentiated smooth muscle cells arranged in cross-linked bundles that permeate cutaneous attachments and collagen fibers. (Hematoxylin & eosin, x100)

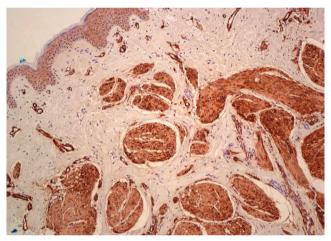

FIGURE 3: Detection of smooth muscle actin. Immunohistochemical test, x100

A diagnostic clue in our case was the pseudo-Darier's sign, which is present in 50% of cases of smooth muscle hamartoma.<sup>2,3</sup> It appears after rubbing the lesion, due to the contraction of the piloerector muscle, and is characterized by skin indentation, piloerection, and color accentuation in a fleeting way.<sup>2</sup> The true Darier's sign, which occurs in mastocytoma, is different as it is characterized by the onset of an erythema that arises after an injury stimulus and persists for one to two minutes due to the longer duration of histamine release and vasodilatation.<sup>1</sup> The diagnosis of muscle hamartoma should be considered before any congenital hair lesion and should be confirmed by biopsy. The absence of hypertrichosis, as occurred in our case, makes the diagnosis even more difficult as it can be confused with the pathologies mentioned above.

Therapeutic intervention is not necessary since congenital smooth muscle hamartoma is a benign tumor of the skin that is not associated with systemic manifestations and is not at risk of becoming malignant.<sup>13</sup> The patient will be kept in clinical follow-up.  $\Box$ 

## ACKNOWLEDGEMENTS

We would like to thank the pathologist Jorge Alberto Thome.

#### REFERENCES

- Eichenfield LF, Frieden IJ, Mathes EF, Zaenglein AL. Dermatologia neonatal e infantil: 3. ed. Rio de Janeiro: Elsevier; 2016. p. 439-41.
- Martín JM, Jordá E, Monteagudo C, Revert A, García L, Alonso V. Hamartoma de músculo liso congénito. Estudio clinicopatológico de tres casos. Med Cutan Iber Lat Am. 2005;33:167-70.
- Palencia AB, Hernández-Pérez M, Ramos-Garibay A. Hamartoma congénito de músculo liso. Presentación de un caso. Rev Cent Dermatol Pascua. 2005;14:149-51.
- Holst VA, Junkins-Hopkins JM, Elenitsas R. Cutaneous smooth muscle neoplasms: clinical features, histologic findings, and treatment options. J Am Acad Dermatol. 2002;46:477-90.
- Günlemez A, Bayramgürler D, Erçin MC, Aktürk A, Arisoy AE.. Congenital smooth muscle hamartoma on the scalp. Int J Dermatol. 2009;48:633-5.

#### JTHORS' CONTRIBUTIONS

Luana Rocco Pereira Copi		0000-0002-6645-5417
Approval of the final version of the manuscript; Conception and planning of the study; Elaboration and writing of the manuscript Obtaining, analyzing and interpreting the data; Effective participation in research orientation; Intellectual participation in propae- deutic and/or therapeutic conduct of the cases studied; Critical review of the literature; Critical review of the manuscript		
Thaís de Freitas Peraro		0000-0002-4136-4375
Elaboration and writing of the manuscript; Obtaining, analyzing and interpreting the data; Critical review of the literature		
Igor Copi		0000-0002-3697-2149
Approval of the final version of the manuscript; Critical review of the manuscript		
Adriana Cristina Caldas		0000-0002-8311-1595
Conception and planning of the study; Effective participation in research orientation; Intellectual participation in propaedeutic and/or therapeutic conduct of the cases studied		

How to cite this article: Copi LRP, Peraro TF, Copi I, Caldas AC. Congenital smooth muscle hamartoma. An Bras Dermatol. 2019;94(3):376-7.