

Scrofuloderma: a diagnostic challenge*

Renan Bernardes de Mello¹, Everton Carlos Siviero do Vale¹, Isabela Guimarães Ribeiro Baeta²

DOI: <http://dx.doi.org/10.1590/abd1806-4841.20188560>

Abstract: Cutaneous tuberculosis is a rare form of extrapulmonary tuberculosis, comprising 1-2% of cases. Caused by *Mycobacterium tuberculosis* or related strains, it presents a wide range of clinical manifestations, mimicking other chronic dermatoses and leading to delayed diagnosis. A case of scrofuloderma is reported, whose diagnosis and treatment were only made six years after onset of the disease.

Keywords: Delayed diagnosis; Diagnosis, differential; *Mycobacterium tuberculosis*; Tuberculosis, cutaneous; Tuberculosis, lymph node

In Brazil, an average of 10,800 cases per year of extrapulmonary tuberculosis were reported from 2012 to 2015.¹ An average of 227 cases of cutaneous tuberculosis are reported annually. Cutaneous tuberculosis can be caused by *Mycobacterium tuberculosis*, *M. bovis*, or the Calmette-Guérin bacillus (BCG). Scrofuloderma and lupus vulgaris are the most prevalent forms, but the occurrence oscillates according to geographic location and age group.²⁻⁴ The clinical presentations vary according to the bacterial load (multibacillary or paucibacillary), PPD reactivity, previous host sensitization and

immune status, exogenous or endogenous acquisition pathway, and tissue response to infection.⁵ The described clinical forms are: tuberculosis verrucosa cutis, tuberculous chancre, lupus vulgaris, scrofuloderma, orificial tuberculosis, metastatic tuberculosis abscess, and miliary tuberculosis.

Scrofuloderma is the result of cutaneous infection adjacent to a tuberculous focus, which may correspond to peripheral ganglionic tuberculosis (the most common form of extrapulmonary tuberculosis in HIV-positive patients and in children), or to bone,

Received 21 June 2018.

Accepted 13 September 2018.

* Work conducted at the Dermatology Service, Hospital das Clínicas, Universidade Federal de Minas Gerais, Belo Horizonte (MG), Brazil.

Financial support: None.

Conflict of interest: None.

¹ Dermatology Service, Hospital das Clínicas, Universidade Federal de Minas Gerais, Belo Horizonte (MG), Brazil.

² Discipline of Dermatology, Medicine Course, Universidade Federal de São João del-Rei, Divinópolis (MG), Brazil.

MAILING ADDRESS:

Renan Bernardes de Mello

E-mail: bernardesrenan@yahoo.com.br

©2019 by Anais Brasileiros de Dermatologia



joint, or testicular tuberculosis. The clinical picture is characterized by the presence of subcutaneous, painless, slowly growing nodules that evolve to ulcers and fistulous tracts with drainage of serous, purulent, or caseous content.^{4,5} The evolution is insidious and can evolve with persistent purulent discharge, chronic ulcers, atrophic sequelae, or spontaneous cure. Cervical lymph nodes are the most frequently compromised, but there may be involvement of the axillary, inguinal and pre- and post-auricular, submandibular, epithroclear and occipital lymph nodes.⁶ The differential diagnosis includes bacterial abscesses, hidradenitis suppurativa, atypical mycobacteriosis, sporotrichosis, gummatous syphilis and actinomycosis. Although traditionally classified as a multibacillary form, the oldest lesions may be paucibacillary and the tuberculin skin test is usually strongly reactive. Histopathological findings include granulomatous inflammatory infiltrate associated with caseous necrosis and the detection of acid-fast bacilli.⁷

We report a case of a 25-year-old man who complained of a painless erythematous nodule in the right supraclavicular region with onset six years previously that ulcerated after approximately 30 days and evolved with the persistence of a secreting fistula. Another similar nodule appeared in the right infraclavicular region after three months. The diagnosis of pyoderma gangrenosum was made, but treatment with prednisone and dapsone was unsuccessful. After four months, other nodules and fistulae appeared in the axillae, left supraclavicular region, and right parasternal region, with persistent purulent secretion (Figures 1 and 2A). The case was treated as hidradenitis suppurativa with antiseptics and oral tetracycline, but without improvement. Patient was admitted to our service due to the appearance of a fluctuating erythematous tumoral mass without local heat, measuring approximately 4cm x 3cm in the left cervical region (Figure 2B). The patient did not present chronic cough, weight loss, fever or other complaints. Complementary exams re-



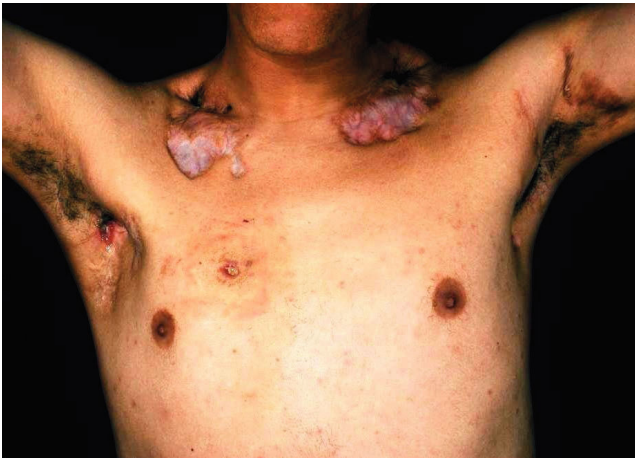

FIGURE 1: Atrophic scars in the supraclavicular regions bilaterally and in the right axilla. Purulent fistulae in the right parasternal region and right axilla



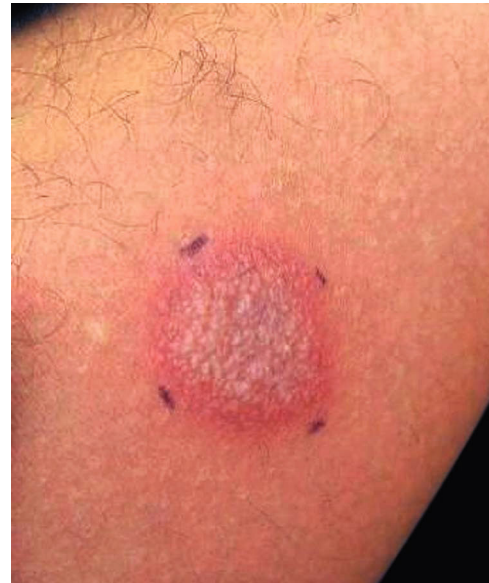

FIGURE 3: Tuberculin skin test result, 25mm x 24mm

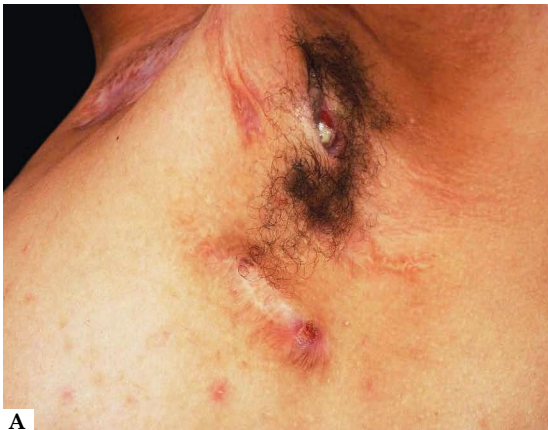

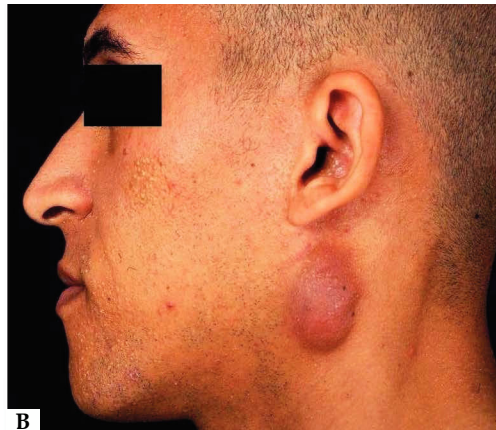

FIGURE 2: A - Purulent fistula in the left axilla. B. Erythematous tumoral mass measuring approximately 4cm x 3cm in the left cervical region



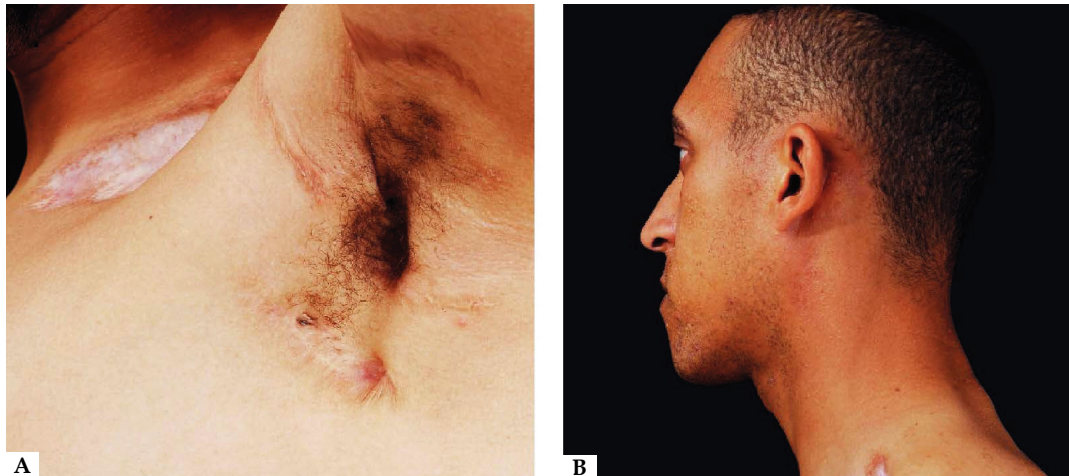

FIGURE 4: A - Absence of purulent secretion and healed fistula in the left axilla following treatment B. Involution of the tumoral mass after six months of treatment

vealed no abnormalities in the front and lateral view chest X-rays, a PPD skin test measuring 25mm x 24mm (Figure 3), and positive secretion smear for acid-fast bacilli in a cervical mass obtained by puncture. Bacterioscopy and fungal and aerobic bacterial cultures were negative. A treatment regimen consisting of two months of rifampicin, isoniazid, pyrazinamide, and ethambutol was proposed, followed by rifampicin and isoniazid for another four months, with clinical remission (Figure 4).□

ACKNOWLEDGMENTS


The authors wish to thank the Pulmonology Service of Hospital das Clínicas (Universidade Federal de Minas Gerais) for collaborative follow-up of the case.

REFERENCES

1. Tabnet.datasus.gov.br [Internet]. Tuberculose - casos confirmados notificados no sistema de informação de agravos de notificação - Brasil, 2012 - 2015 [cited 2017 Oct 29]. Available from: <http://tabnet.datasus.gov.br/cgi/tabcgi.exe?sinanet/cnv/tubercbr.def>.
2. Bhutto AM, Solangi A, Khaskhely NM, Arakaki H, Nonaka S. Clinical and epidemiological observations of cutaneous tuberculosis in Larkana, Pakistan. *Int J Dermatol*. 2002;41:159-65.
3. Dwari BC, Ghosh A, Paudel R, Kishore P. A clinicoepidemiological study of 50 cases of cutaneous tuberculosis in a tertiary care teaching hospital in Pokhara, Nepal. *Indian J Dermatol*. 2010;55:233-7.
4. Santos JB, Figueiredo AR, Ferraz CE, Oliveira MH, Silva PG, Medeiros VL. Cutaneous tuberculosis: epidemiologic, etiopathogenic and clinical aspects - part I. *An Bras Dermatol*. 2014;89:219-28.
5. Frankel A, Penrose C, Emer J. Cutaneous tuberculosis: a practical case report and review for the dermatologist. *J Clin Aesthet Dermatol*. 2009;2:19-27.
6. Sethuraman G, Ramesh V. Cutaneous tuberculosis in children. *Pediatr Dermatol*. 2013;30:7-16.
7. Hill MK, Sanders CV. Cutaneous tuberculosis. *Microbiol Spectr*. 2017;5:TNM17-0010-2016.


AUTHORS' CONTRIBUTIONS

Renan Bernardes de Mello

 ORCID 0000-0002-7586-0799


Conception and planning of the study; Intellectual participation in propaedeutic and/or therapeutic conduct of the cases studied; Critical review of the literature; Elaboration and writing of the manuscript; Critical review of the manuscript; Approval of the final version for publication

Everton Carlos Siviero do Vale

 ORCID 0000-0002-9172-3639

Conception and planning of the study; Effective participation in research orientation; Intellectual participation in propaedeutic and/or therapeutic conduct of the cases studied; Critical review of the literature; Elaboration and writing of the manuscript; Critical review of the manuscript; Approval of the final version for publication

Isabela Guimarães Ribeiro Baeta

 ORCID 0000-0002-1243-7870

Intellectual participation in propaedeutic and/or therapeutic conduct of the cases studied; Approval of the final version for publication

How to cite this article: Mello RB, Vale ECS, Baeta IGR. Scrofuloderma: a diagnostic challenge. *An Bras Dermatol*. 2019;94(1):102-4.